NEOPLASIAS EPITELIALES



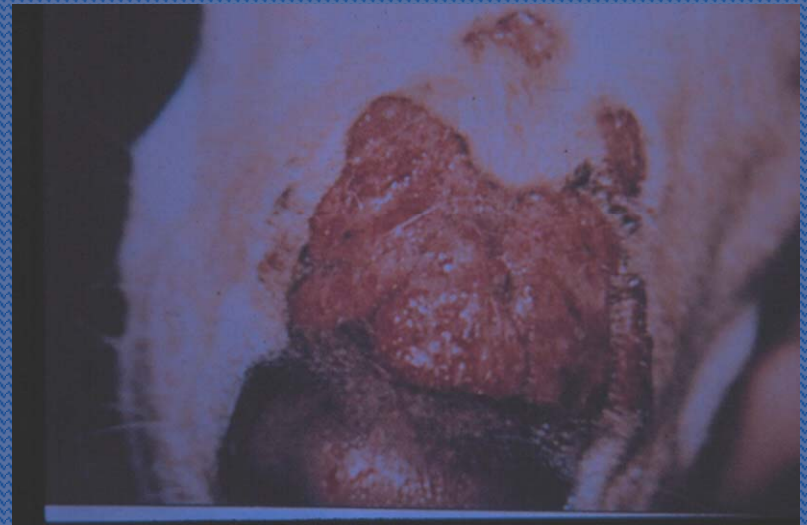

CARCINOMA EPIDERMIOIDE



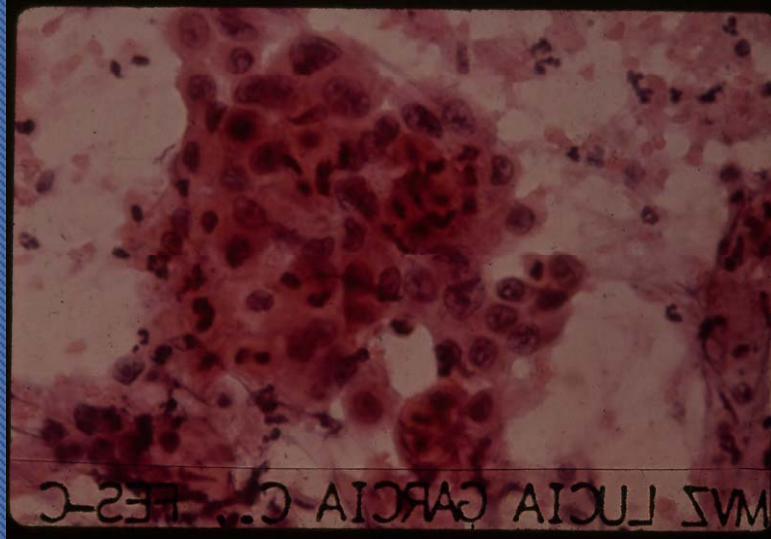

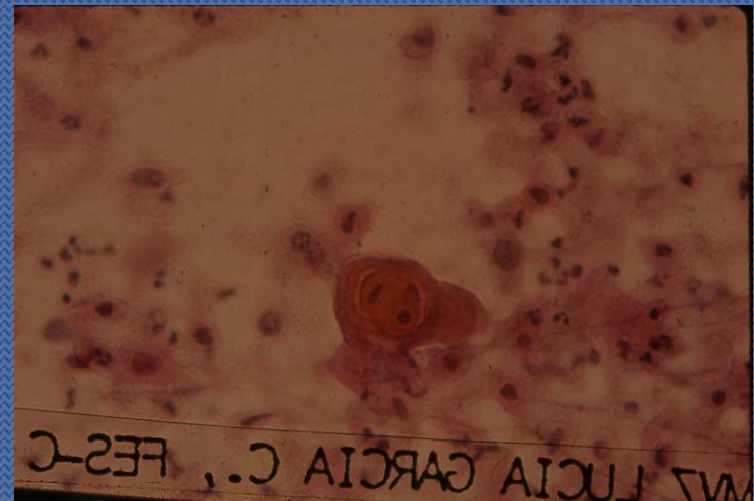

ADENOMAS

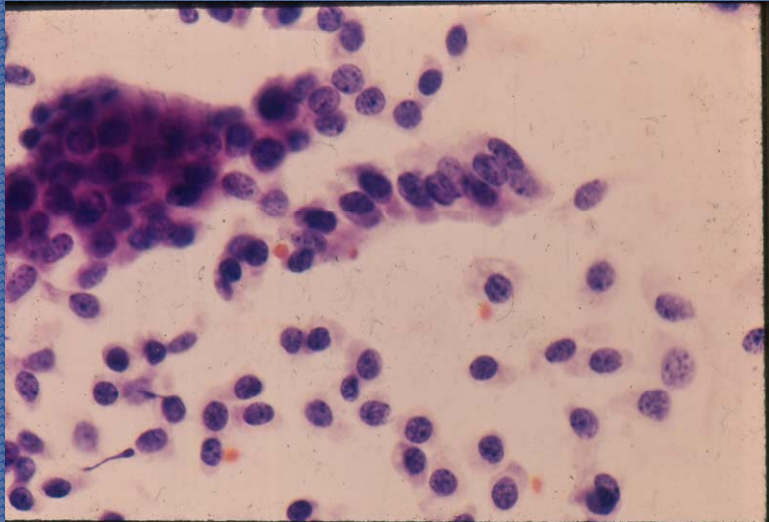

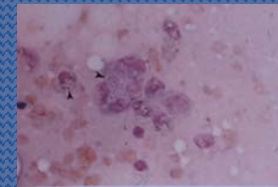

Figure 1

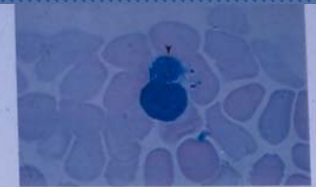

Figure 2

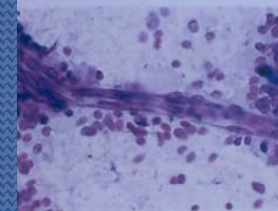

Figure 3

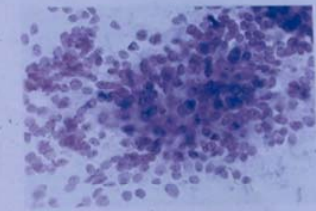

Figure 4

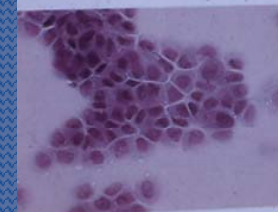

Figure 5

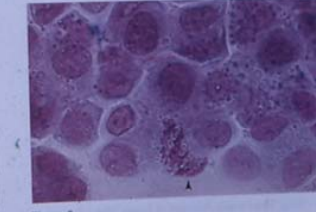

Figure 6



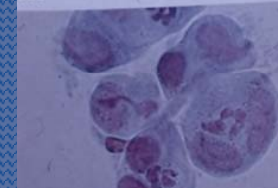

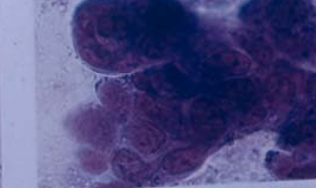

Neoplasias de anexos de piel



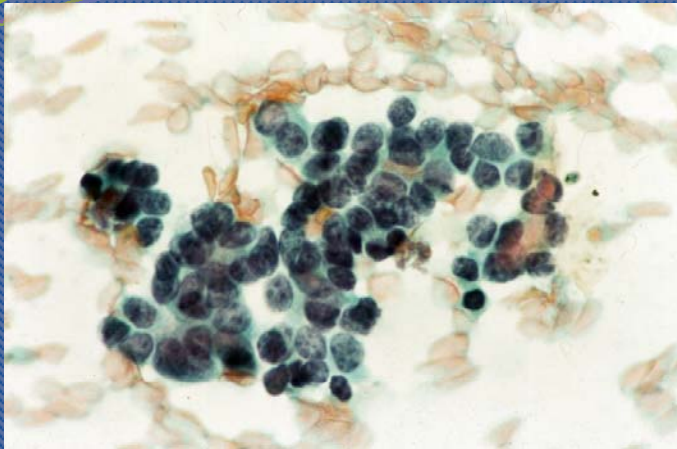

Tricoblastoma o tumor de células basales



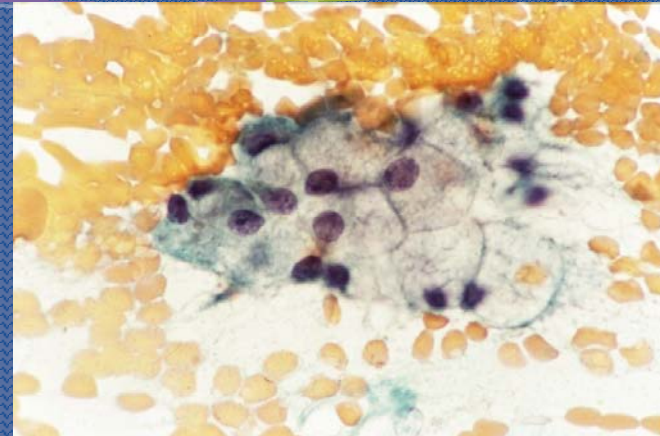

Adenoma sebáceo



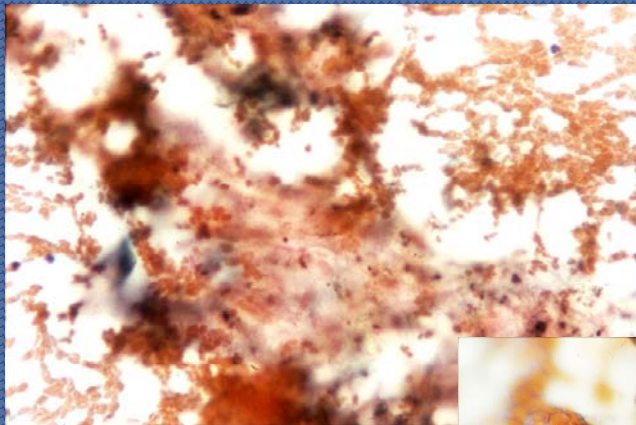

Quiste epidermoide vs.
Tricoepitelioma



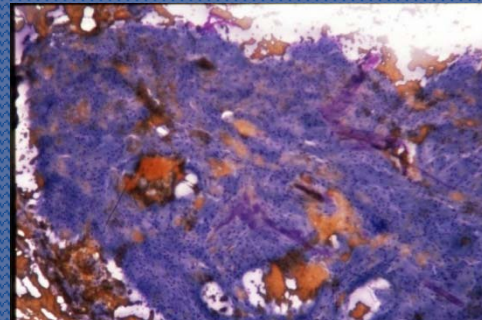

Adenoma de glándulas
Hepatoides o perianales



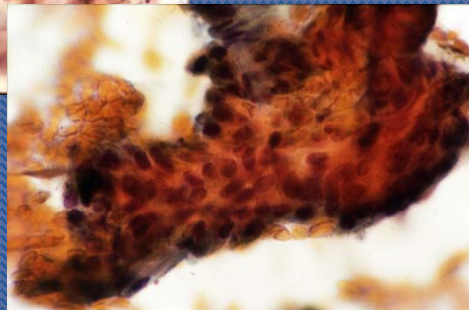

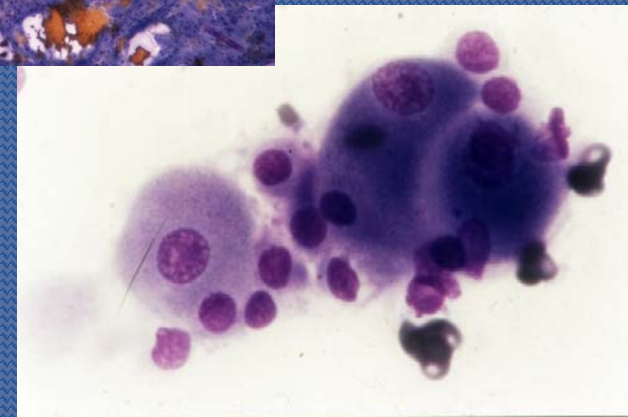

Neoplasias de glándula mamaria



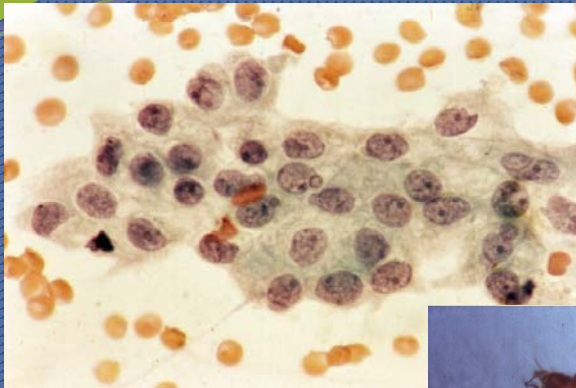

Adenoma



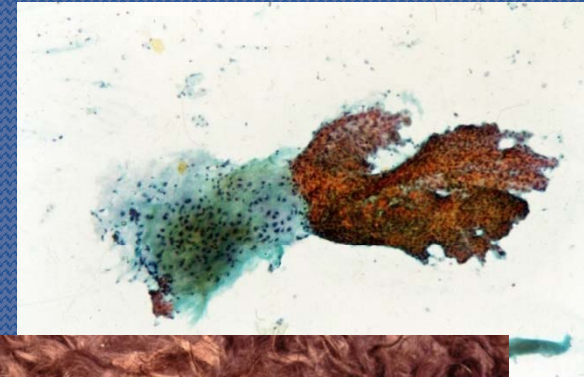

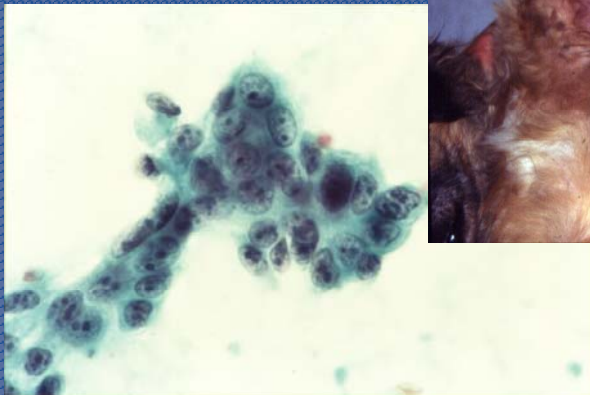

C. simple



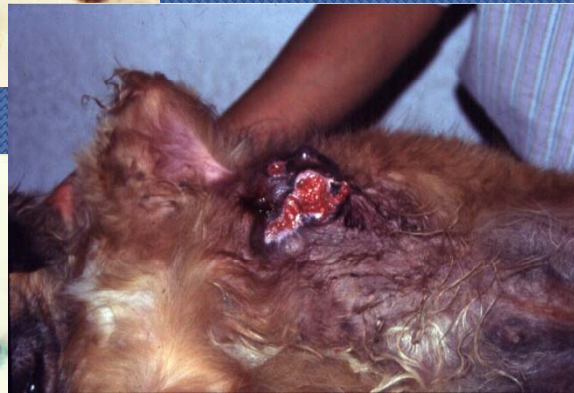

Carcinoma

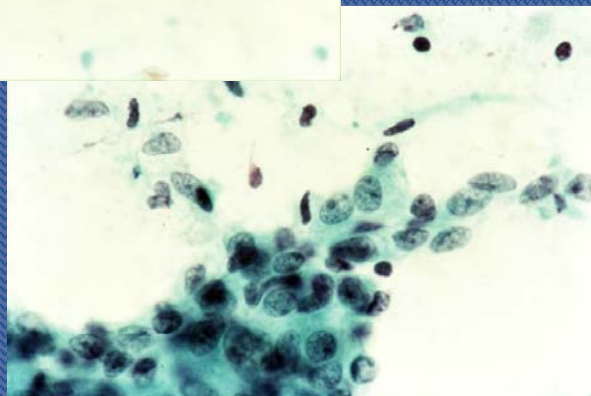

C. complejo

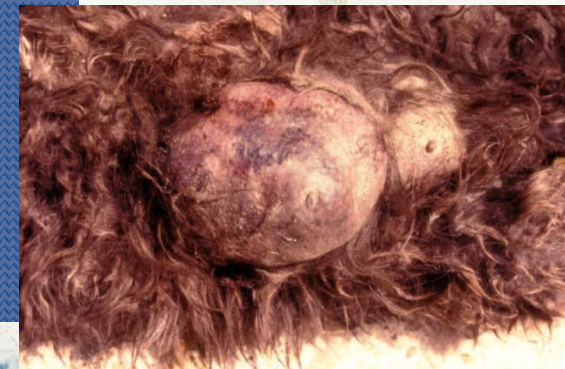

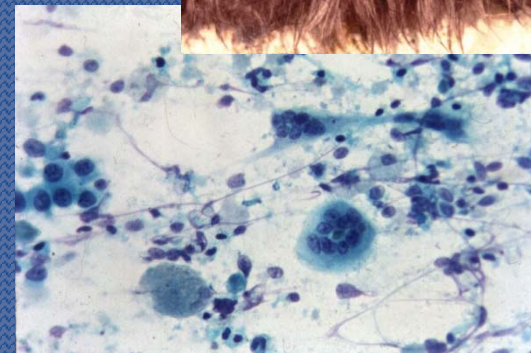

Carcinosarcoma

Neoplasias testiculares



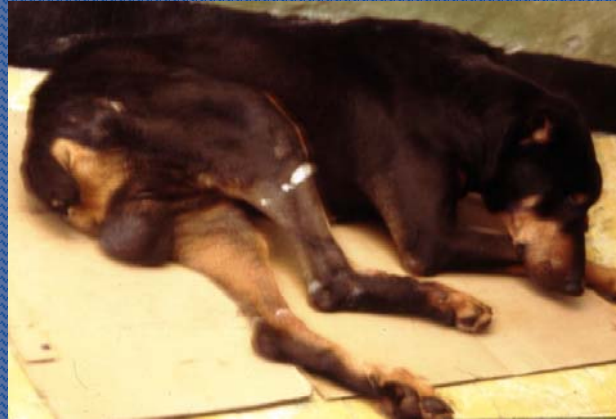

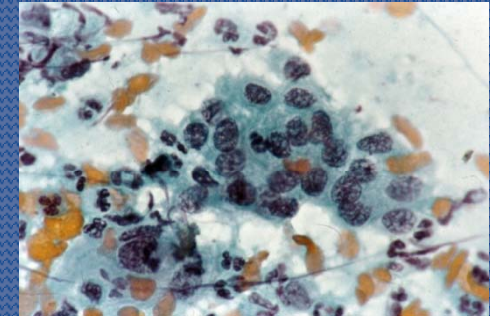

Orchitis



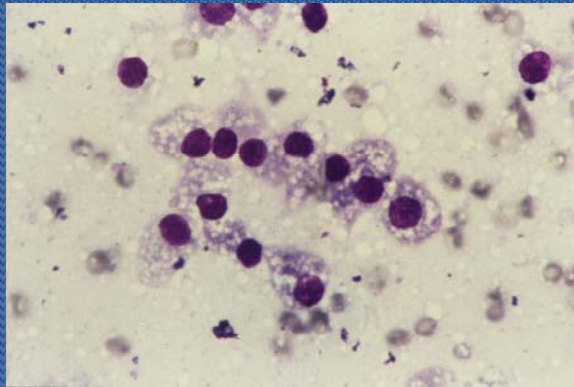

T.Células Leydig



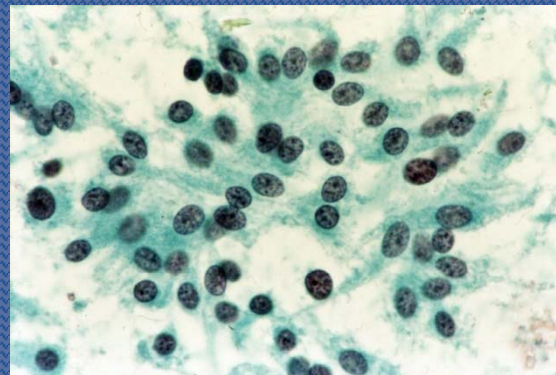

T. Células de sertoli



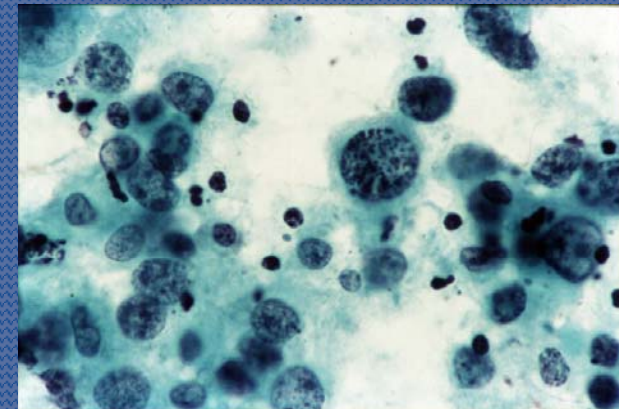

Seminoma

Neoplasias de células fusiformes

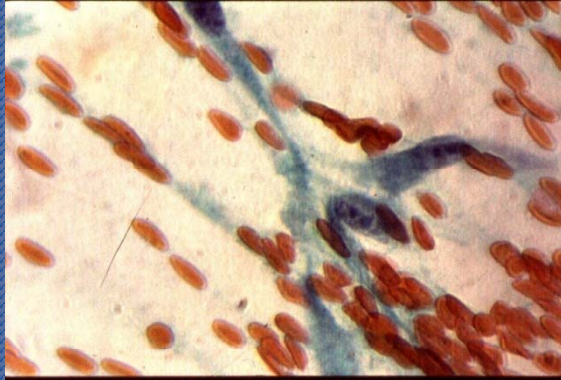

Fibrosarcoma

Hemangioma



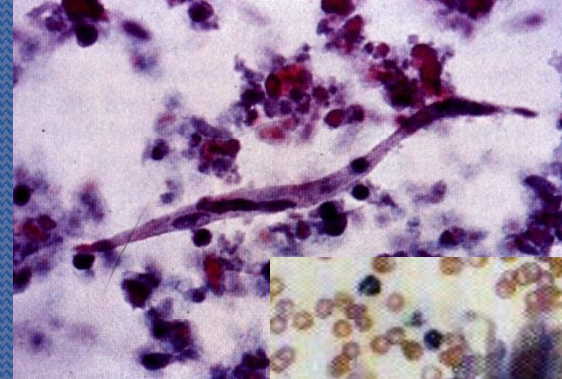

Hemangiosarcoma



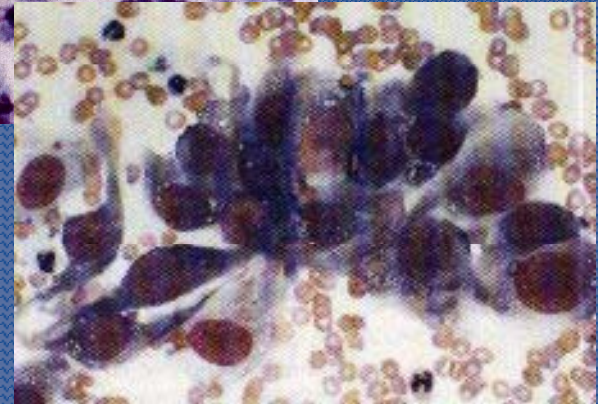

Hemangiopericitoma



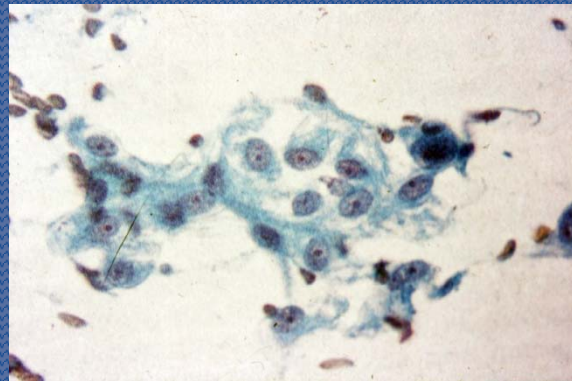

Leiomioma



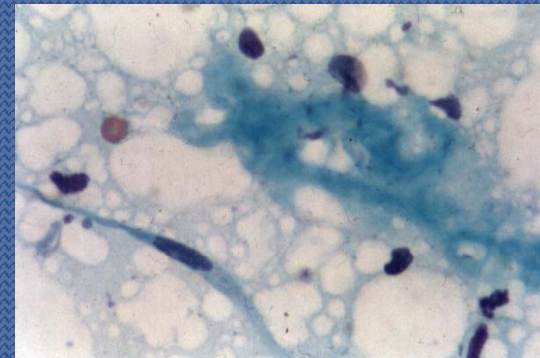

CONDROSARCOMA



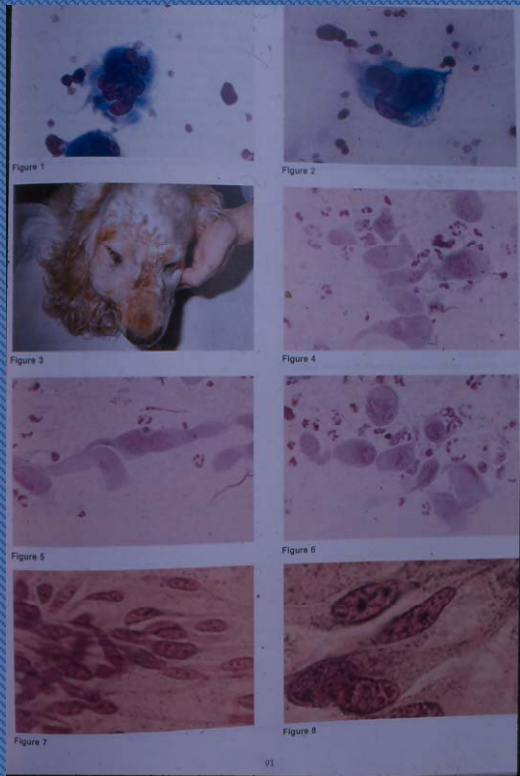

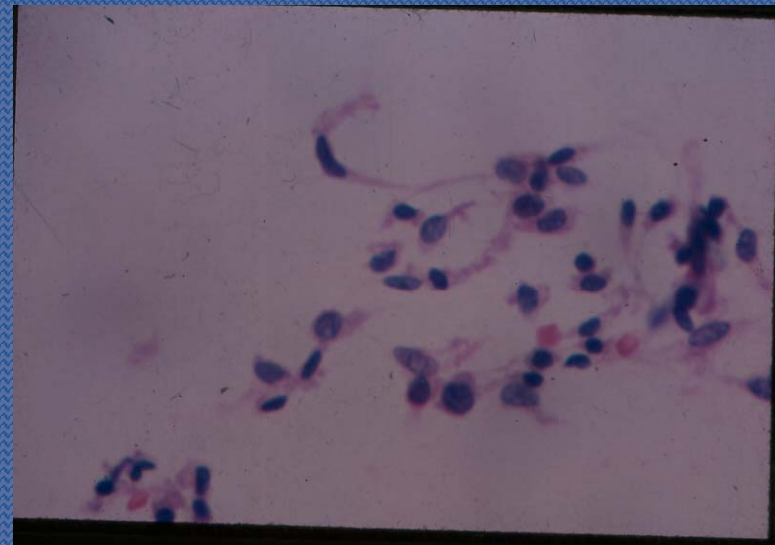

LIPOMA

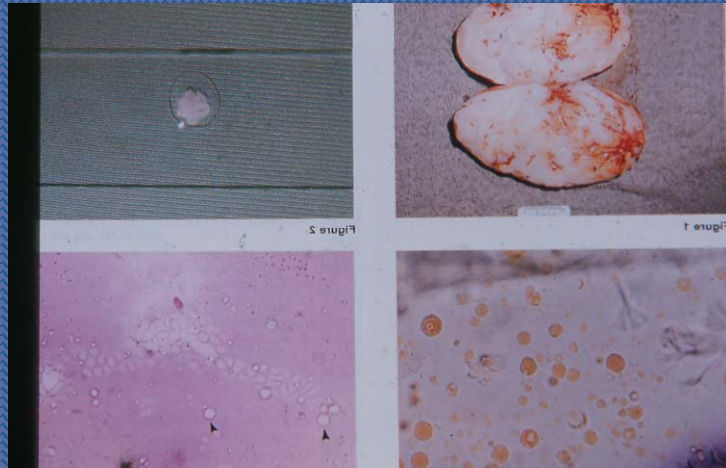

MELANOMA

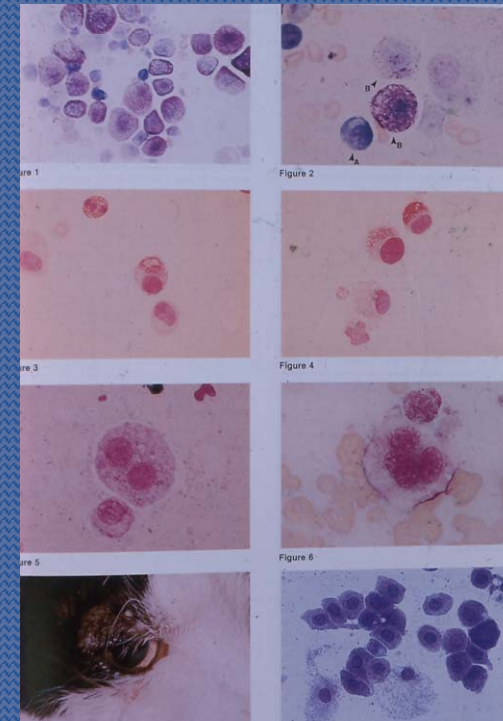

TUMORES CEL. REDONDAS

HISTIOCITOMA



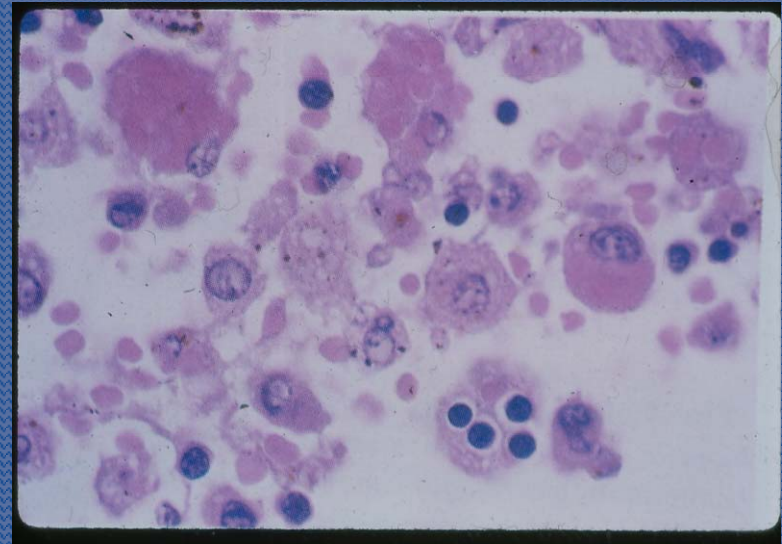

MASTOCITOMA



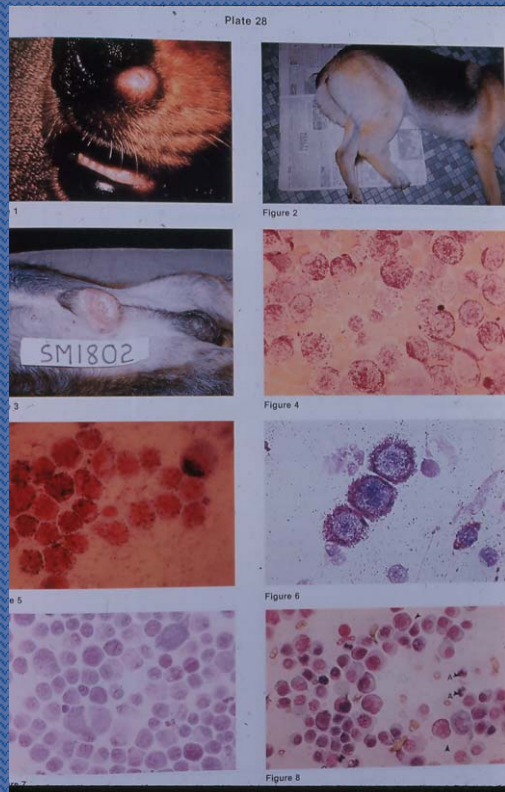

TVT



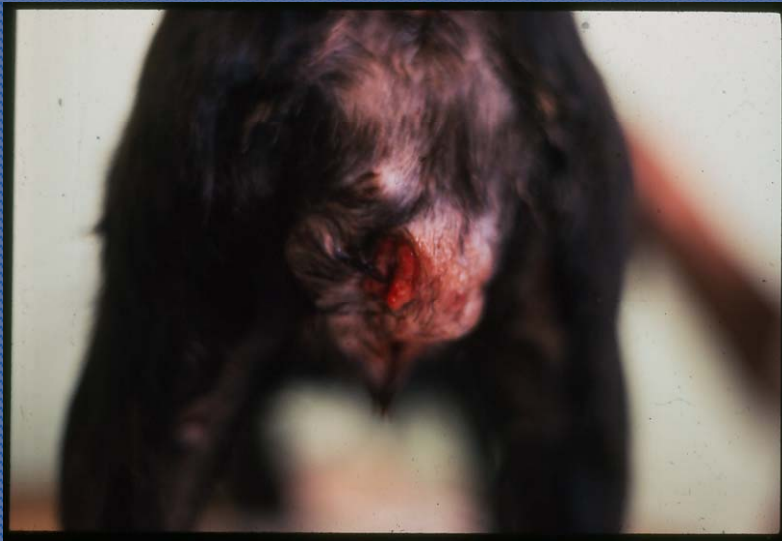

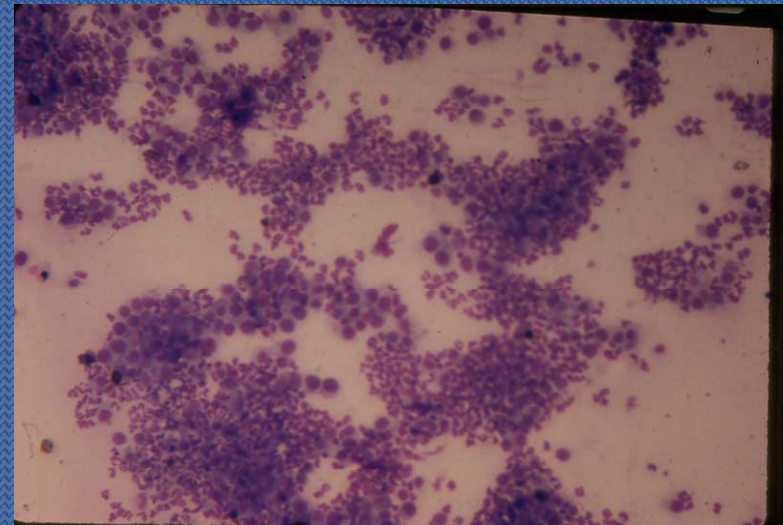

LINFOMA

