

**FACULTAD DE ESTUDIOS
SUPERIORES CUAUTITLÁN
UNAM**

Histología Normal

SECCIÓN CIENCIAS DE LA SALUD ANIMAL: PATOLOGÍA



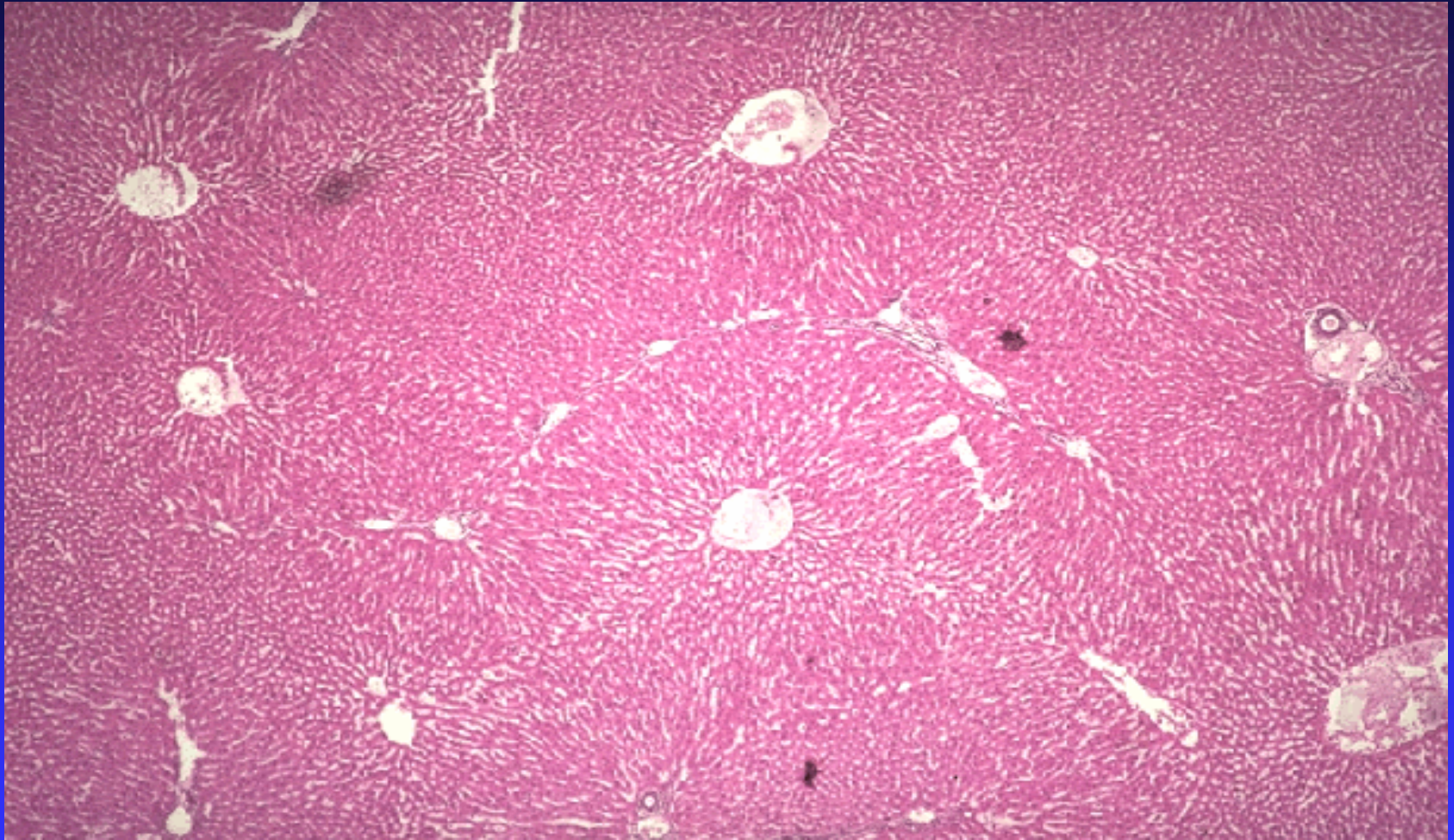

HIGADO 4x



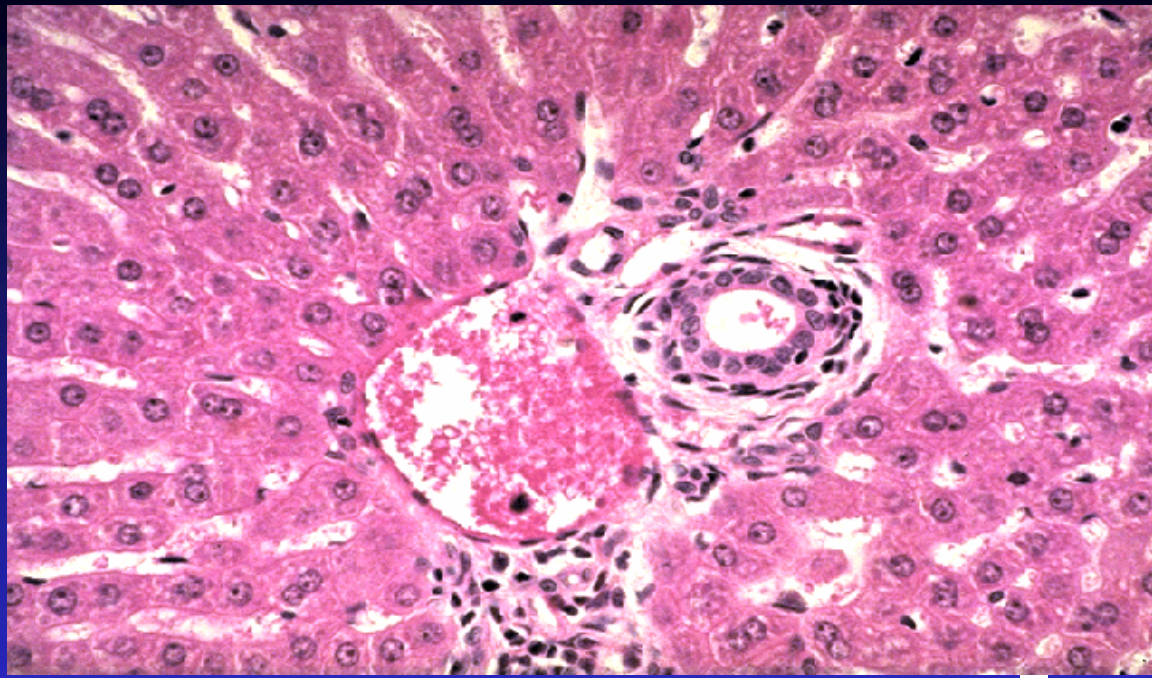

HIGADO 40x
ESPACIO PORTA



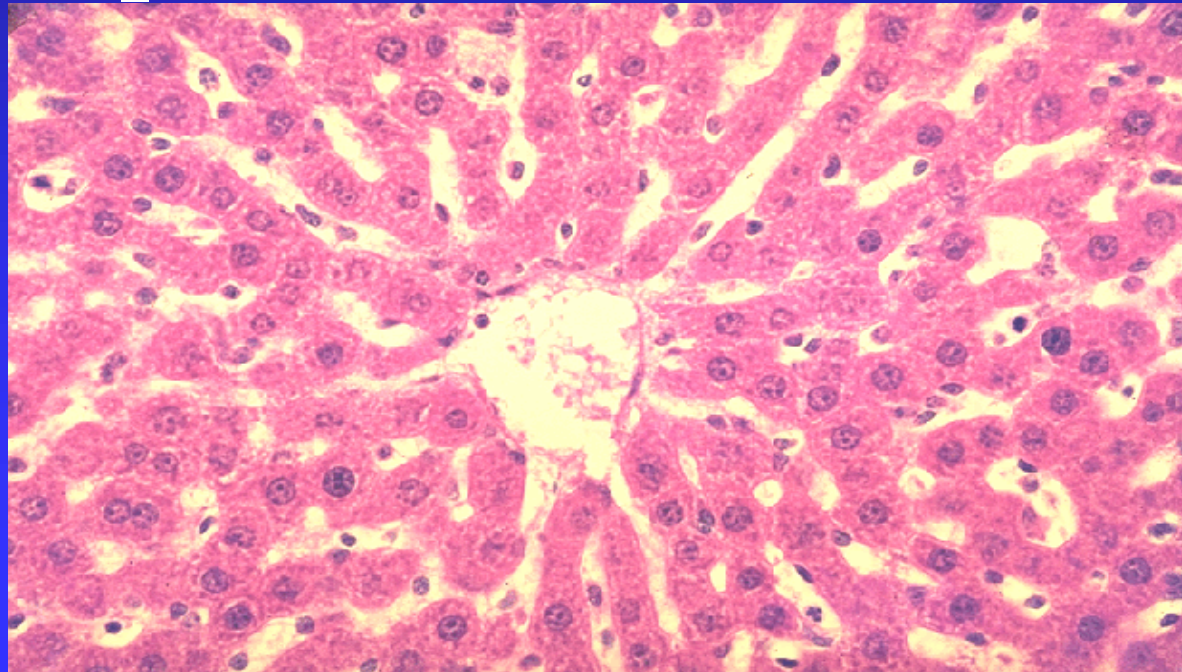

HIGADO 40x
VENA CENTRAL



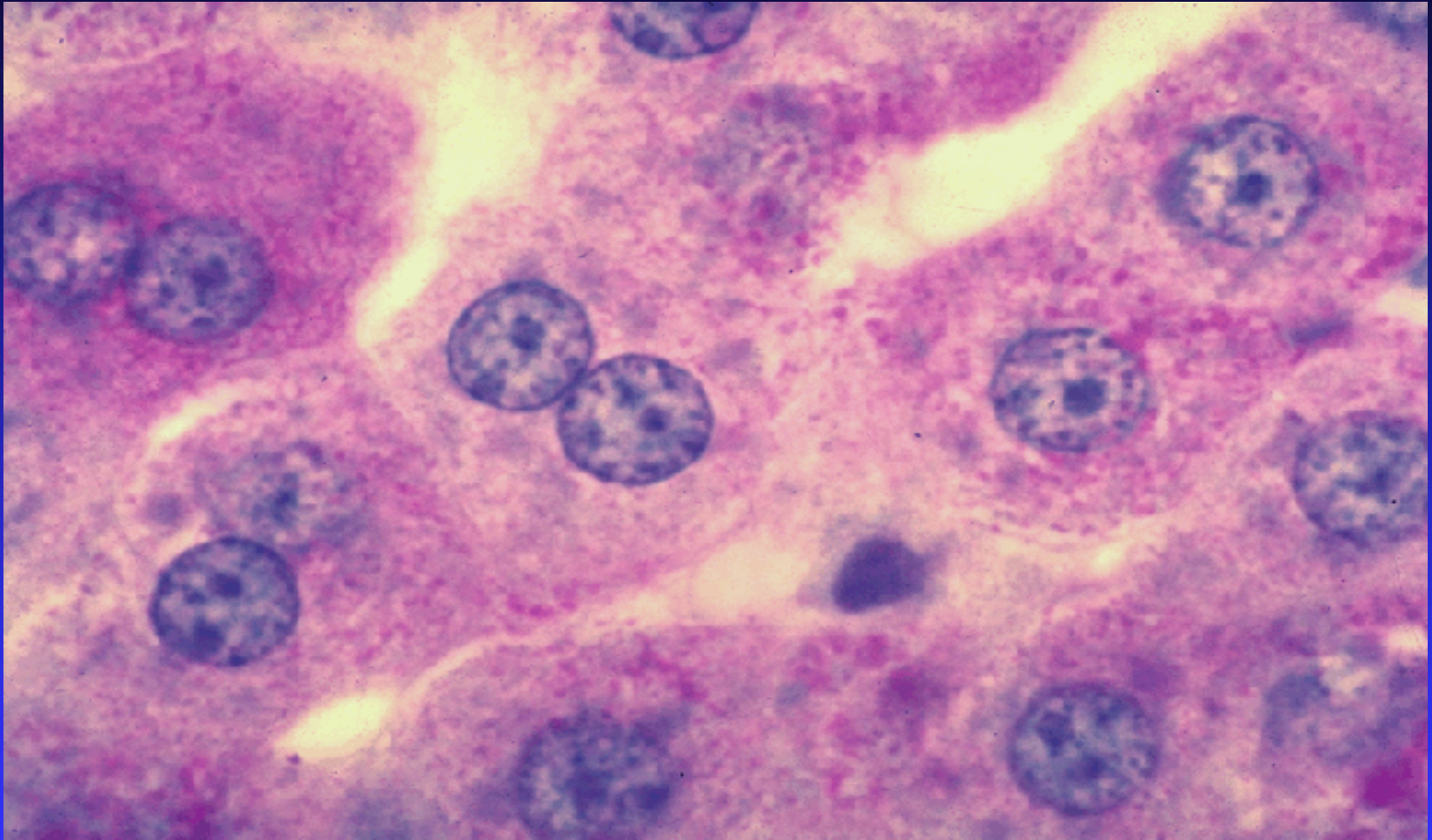

HIGADO 100x HEPATOCITO



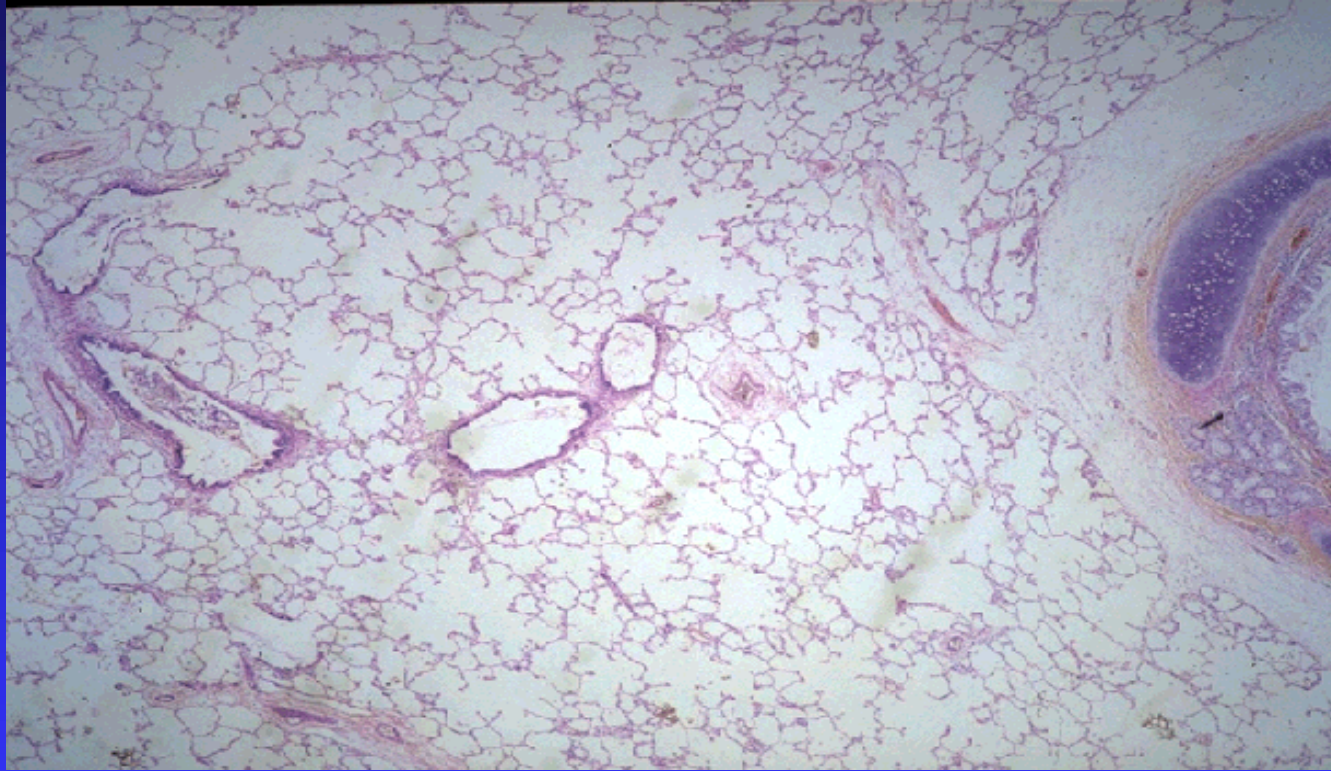

PULMON 4x



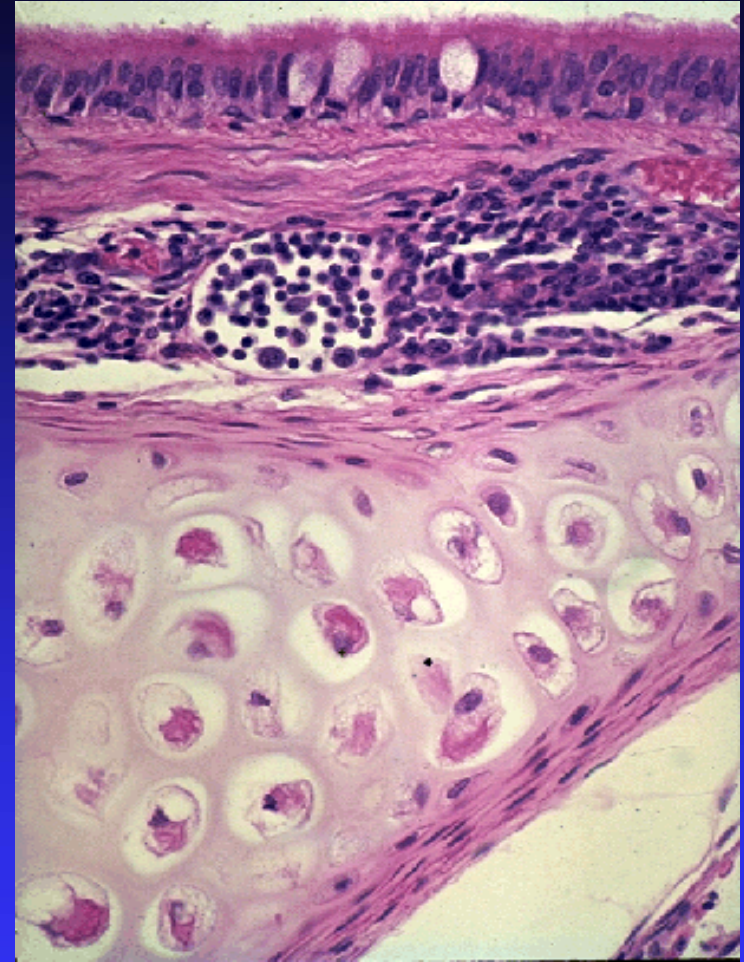

PULMON 40x
BRONQUIO



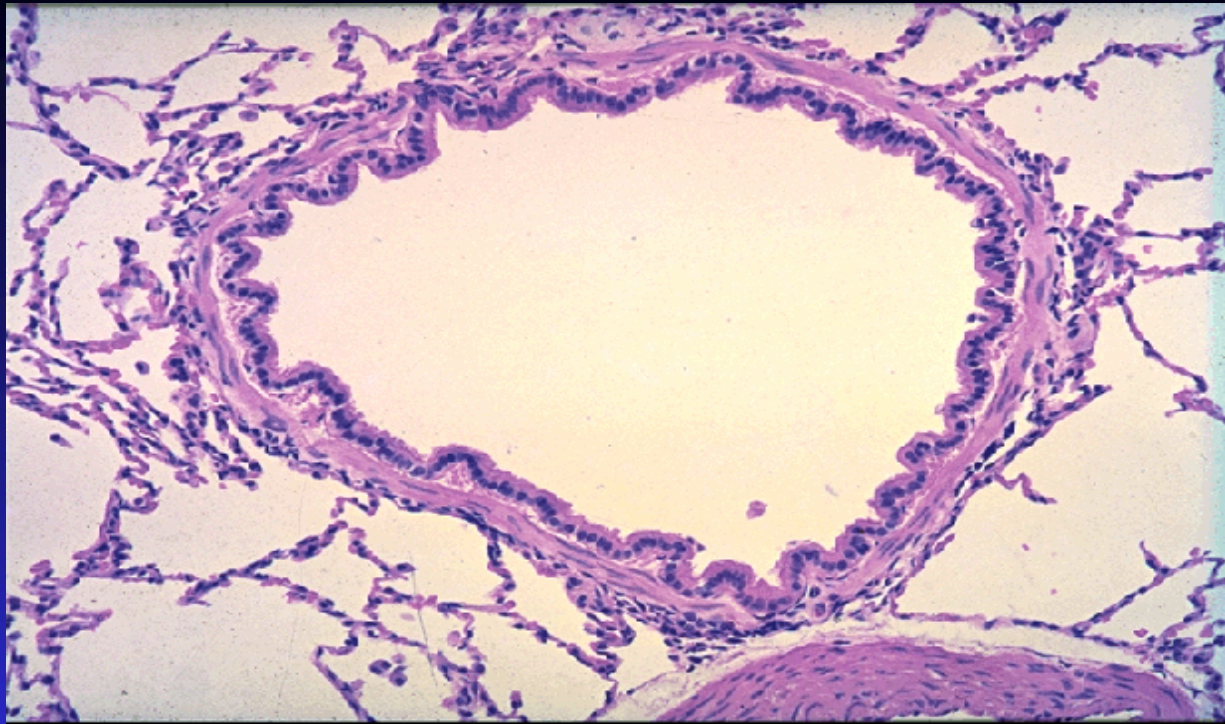

PULMON 40x
BRONQUIOLO



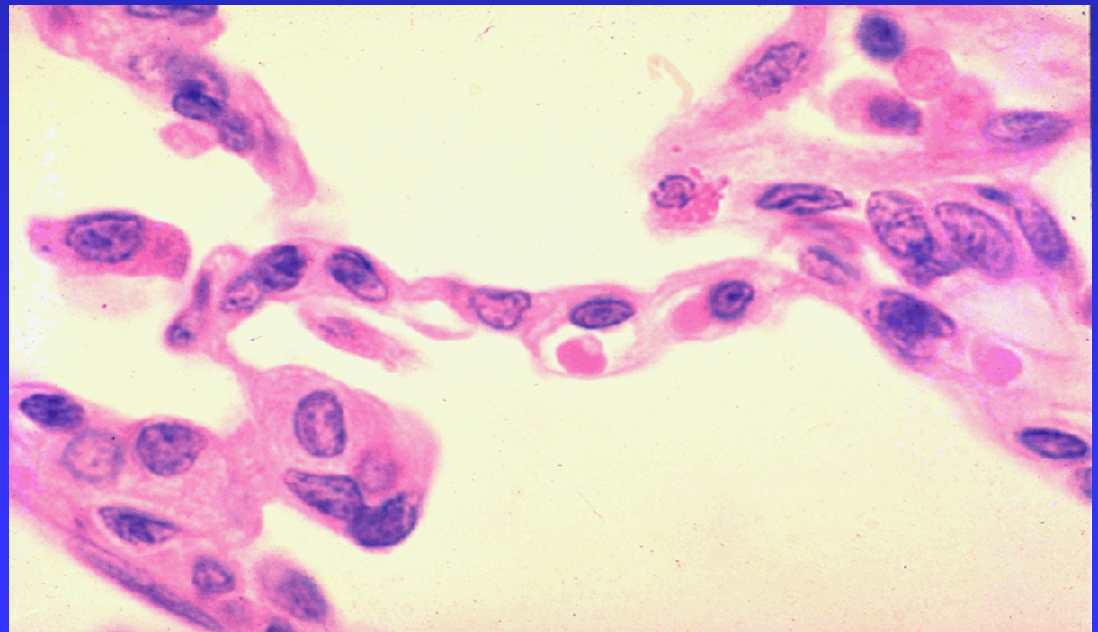

PULMON 100x
ALVEOLO



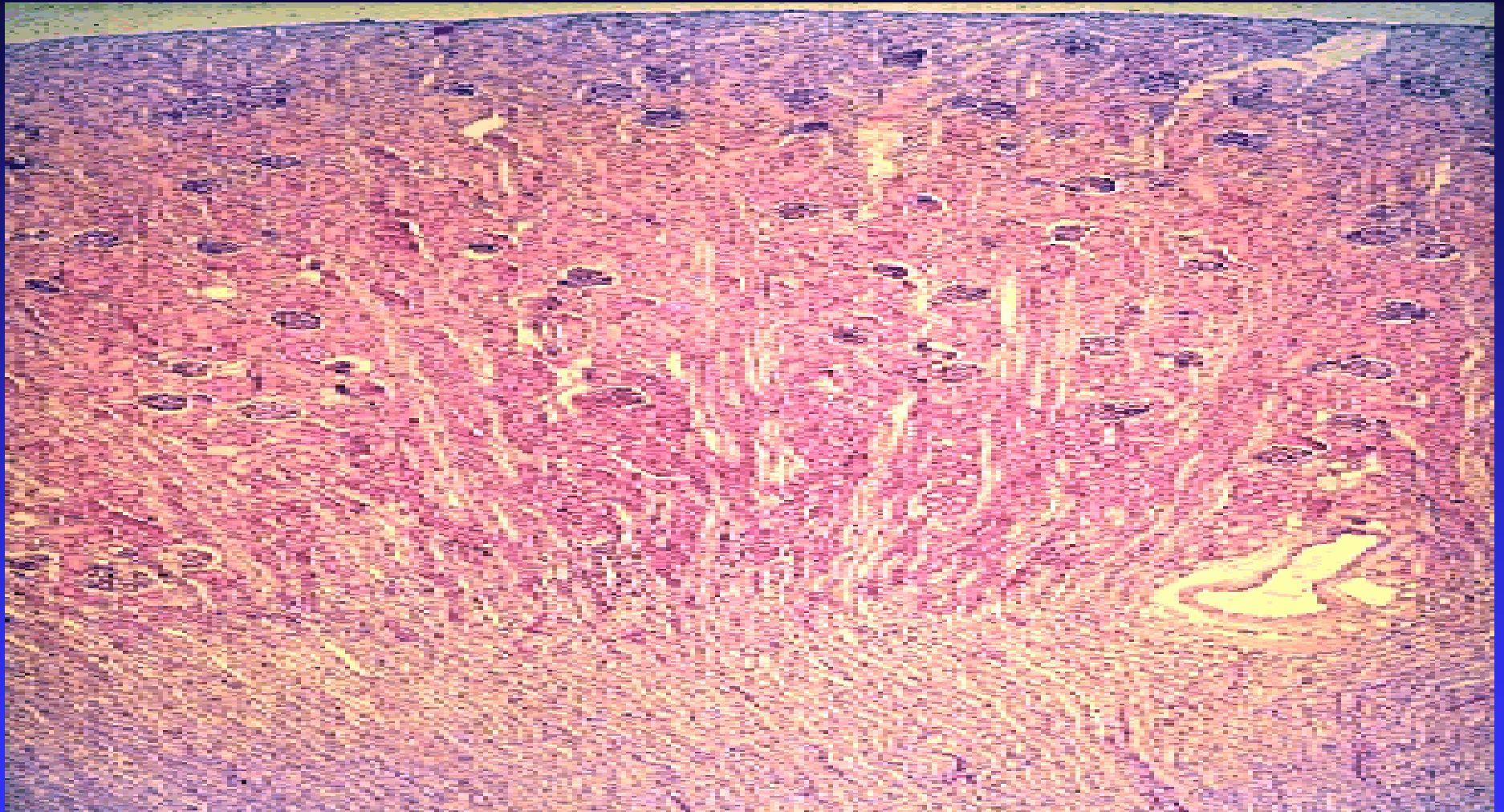

RIÑON 4x



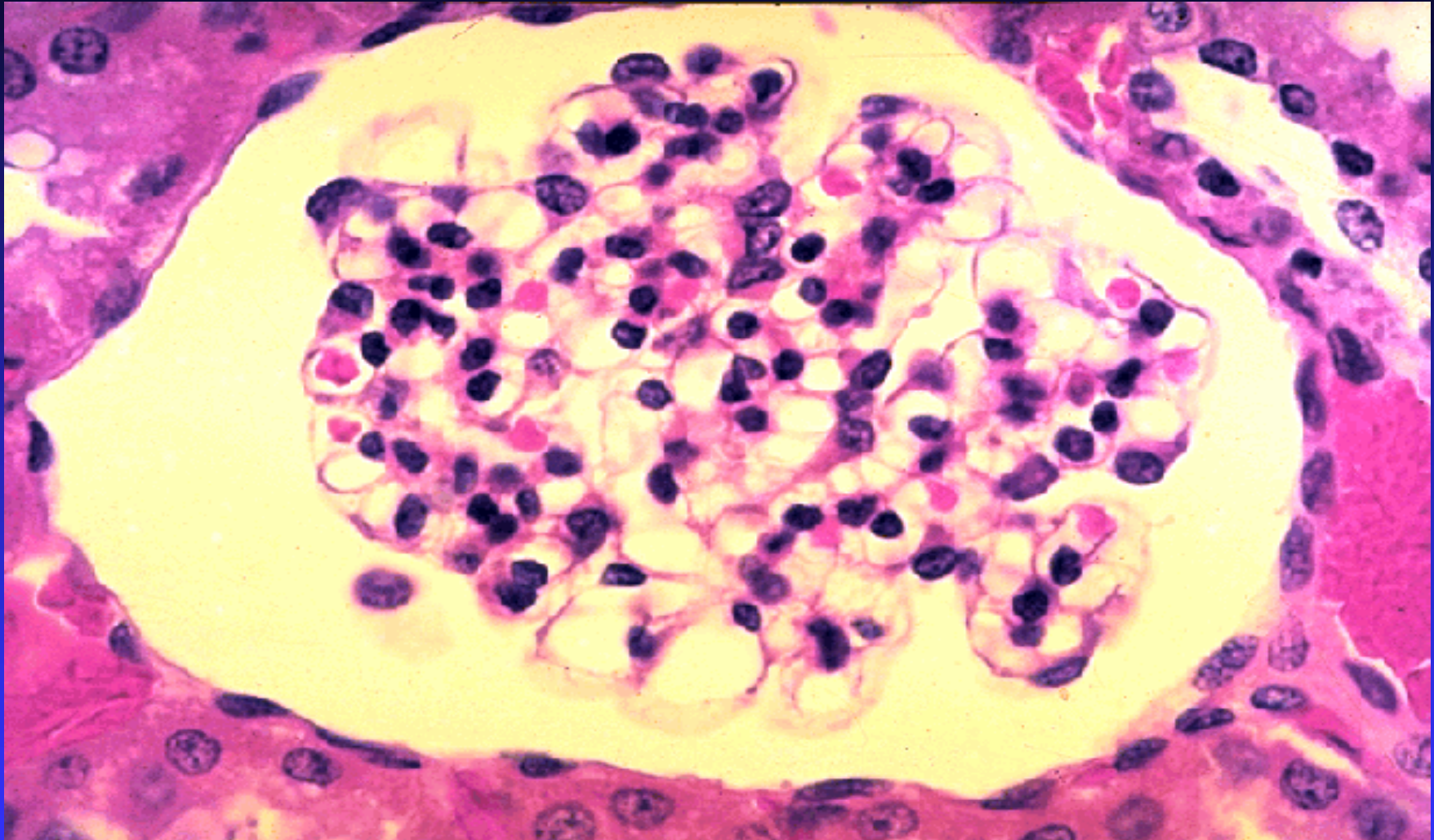

RIÑON 40x
CORPUSCULO



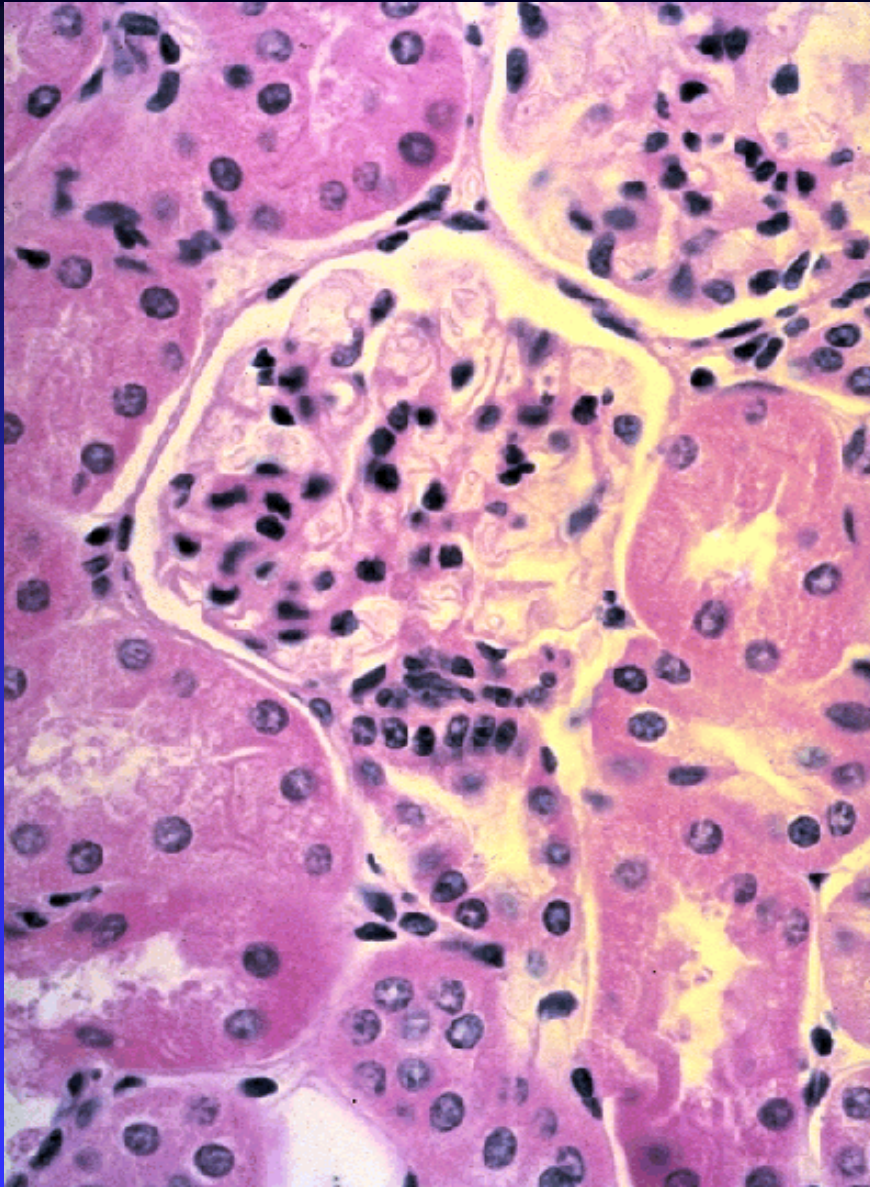

RIÑON 40x TCD Y TCP



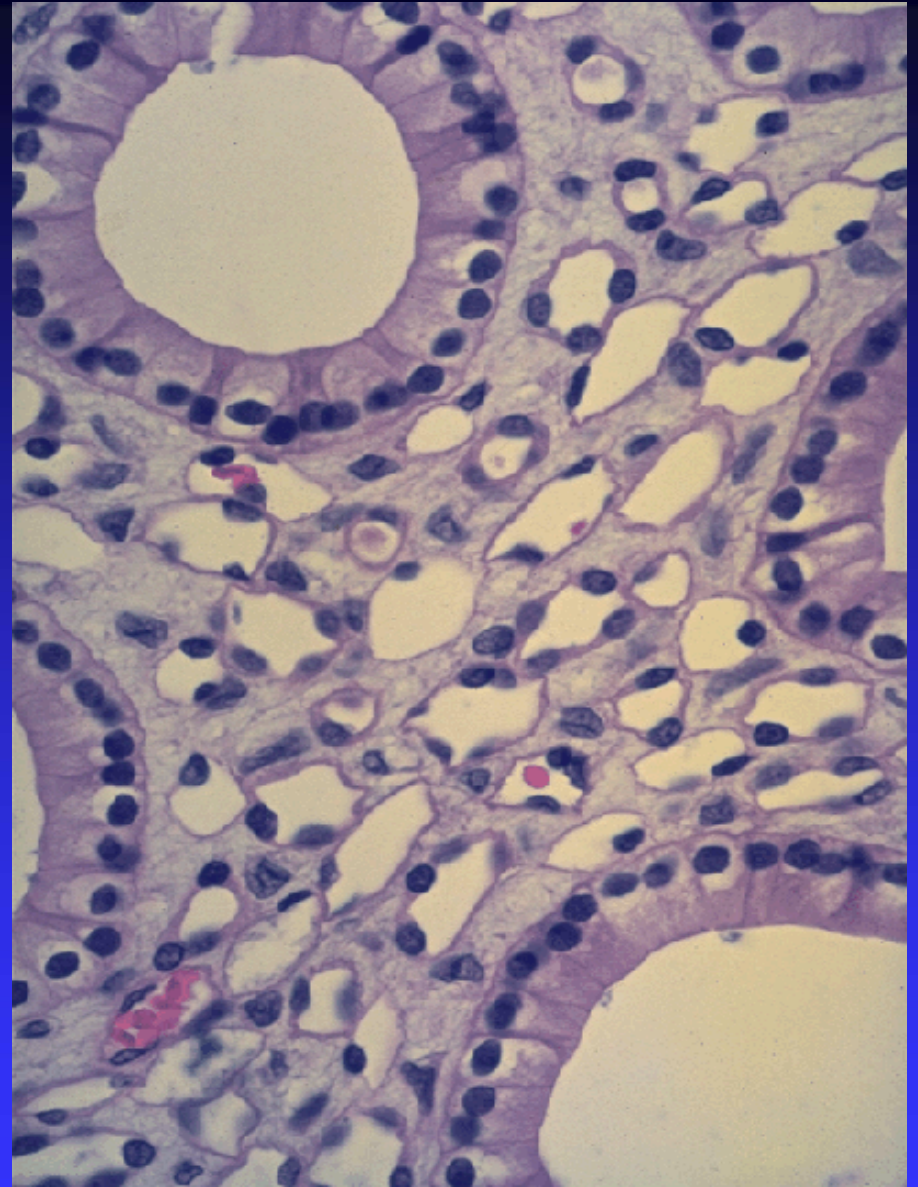

RIÑÓN 40x TCD



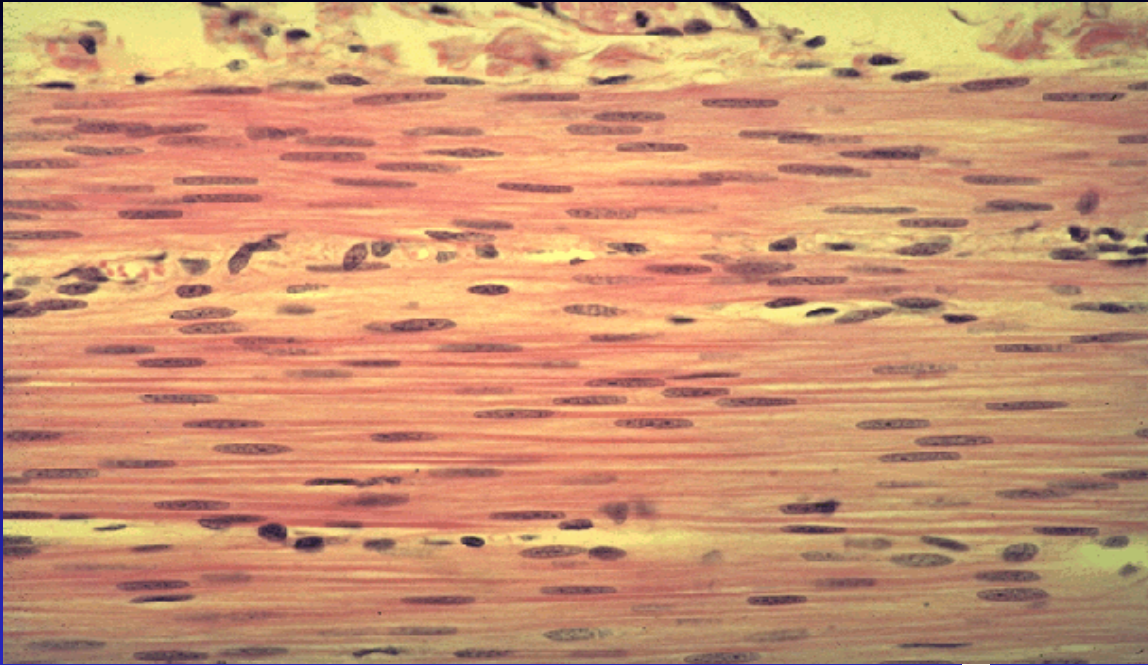

MÚSCULO LISO 4x



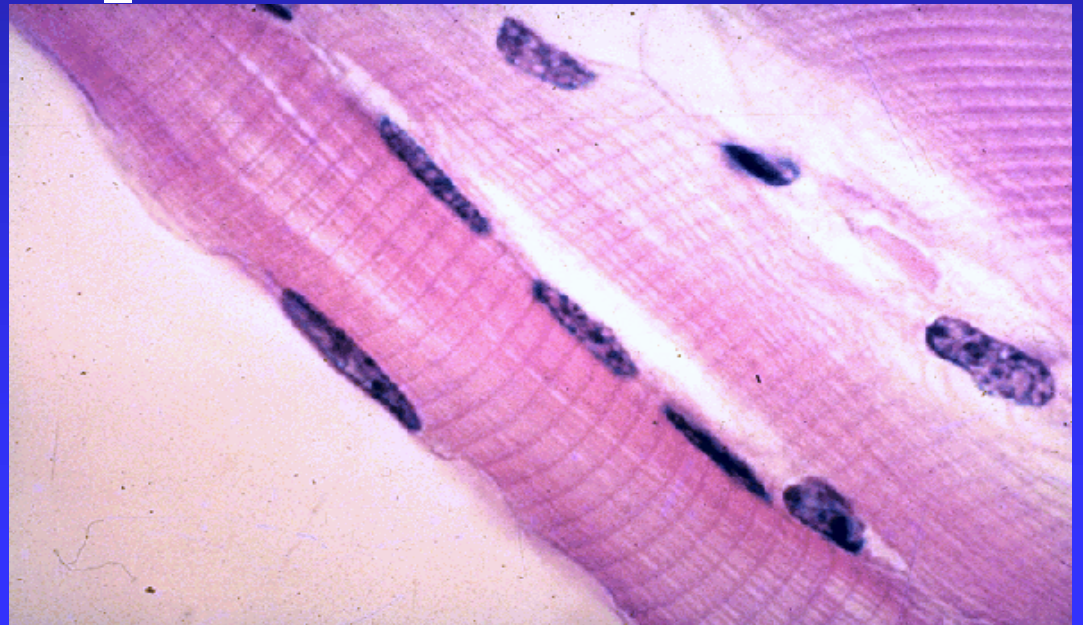

**MÚSCULO ESTRIADO
ESQUELETICO 100x**



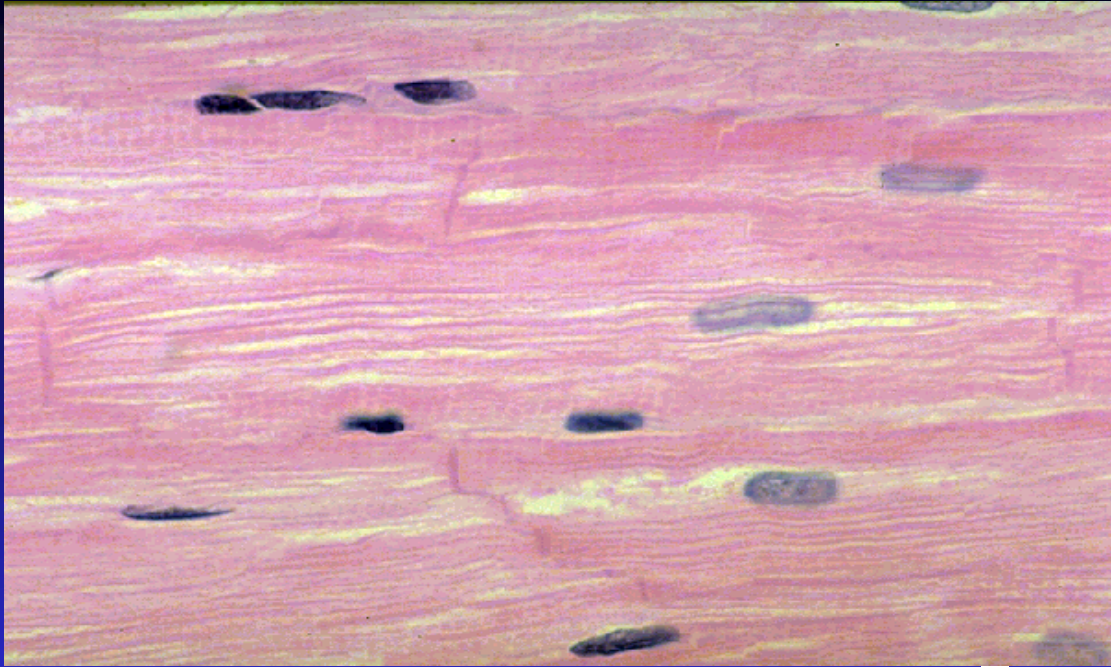

**MÚSCULO ESTRIADO
CARDIACO 40x**



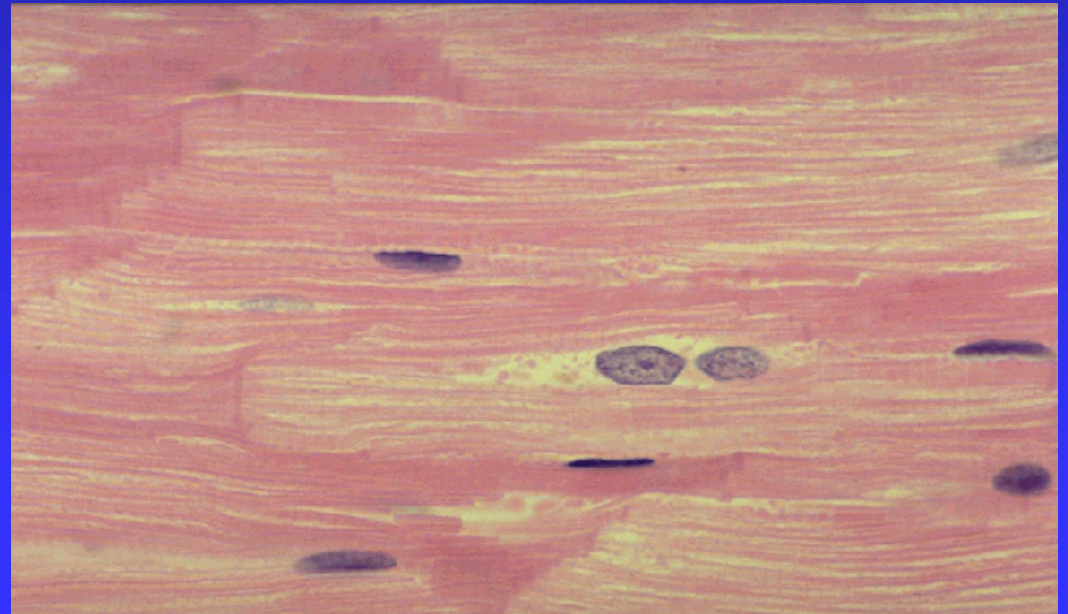

**MÚSCULO ESTRIADO
CARDIACO 40x**



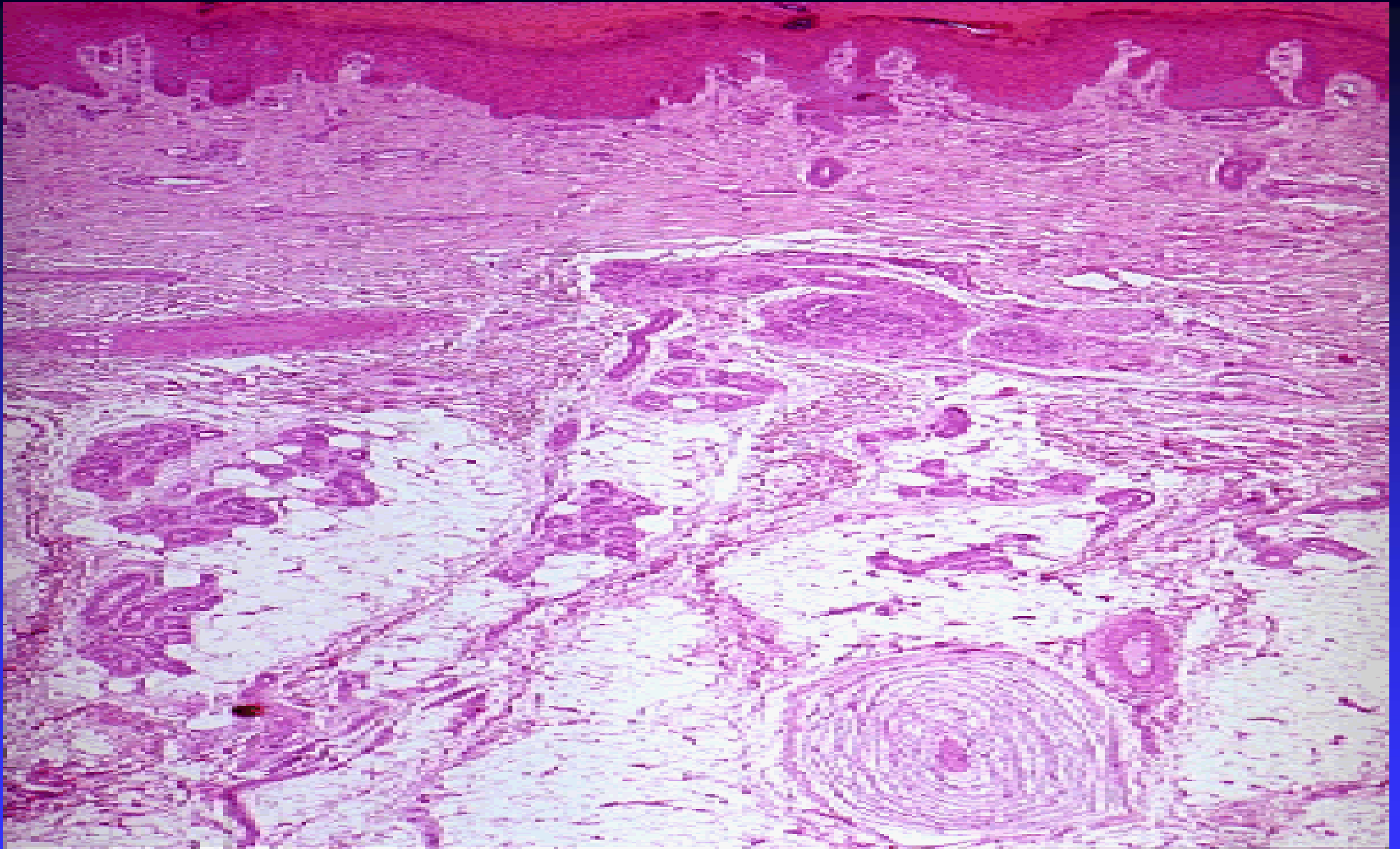

PIEL 4x



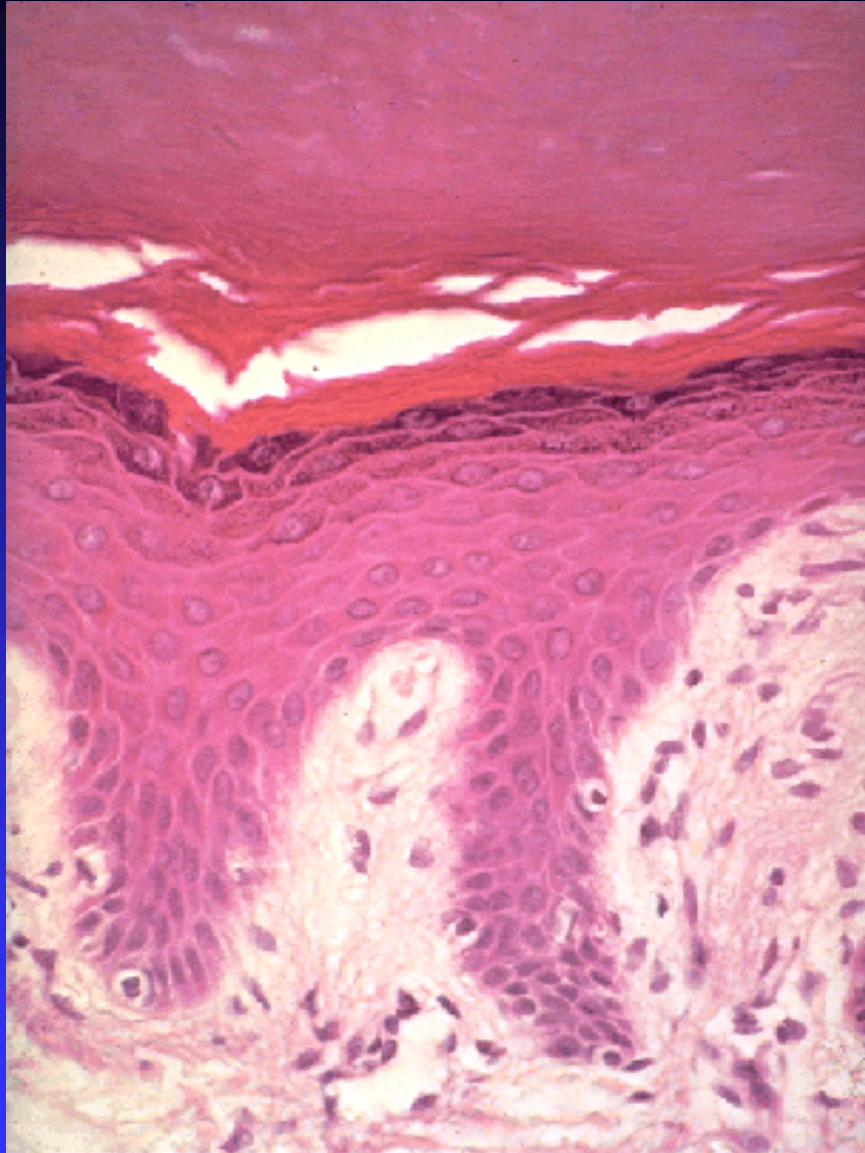

PIEL EPIDERMIS 40x

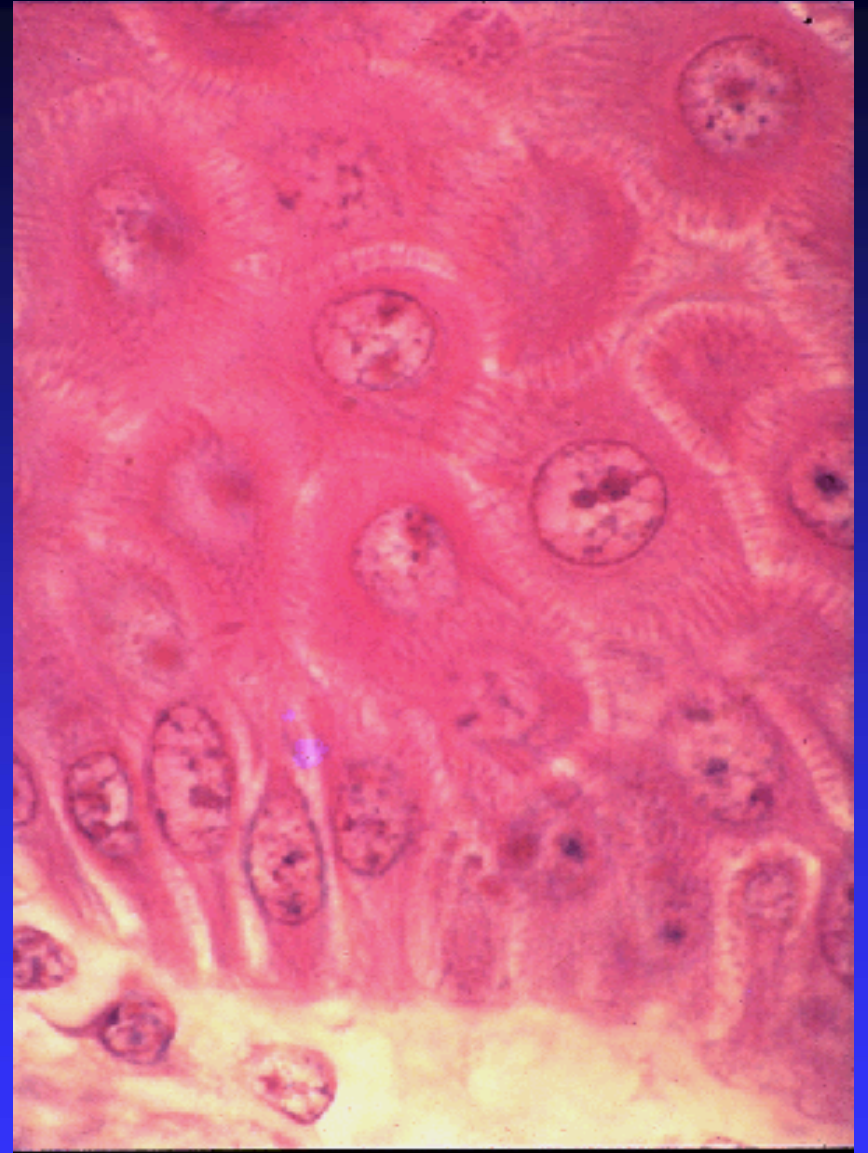

**PIEL ESTRATO BASAL Y
ESPINOSO 100x**

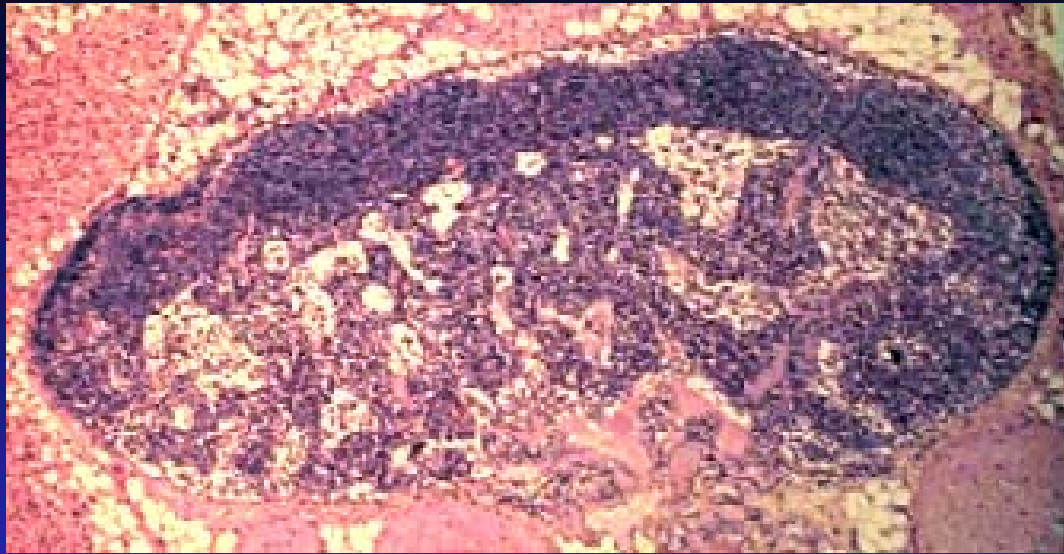

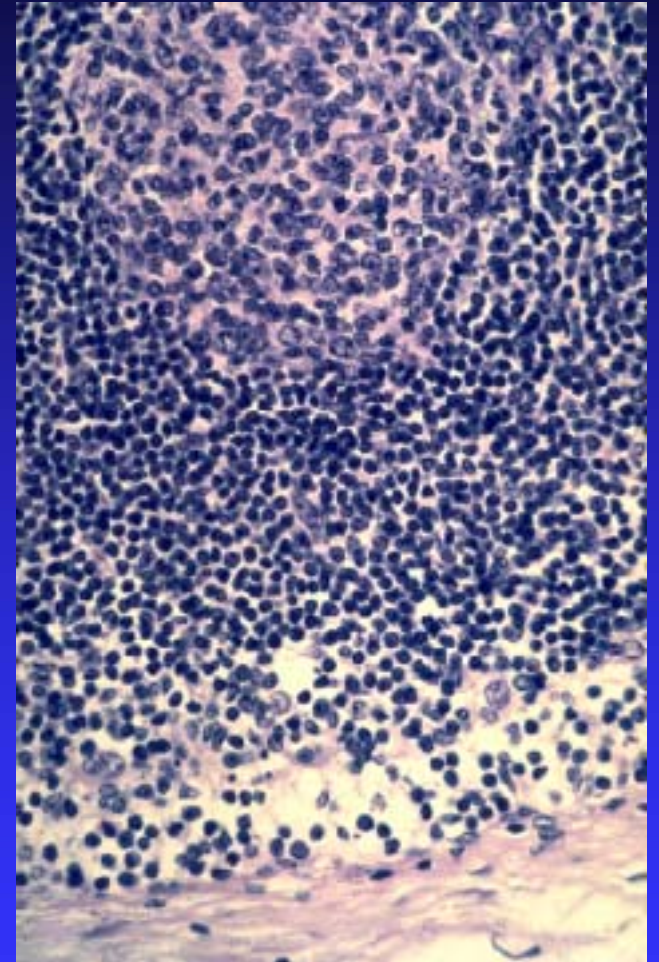

LINFONODO

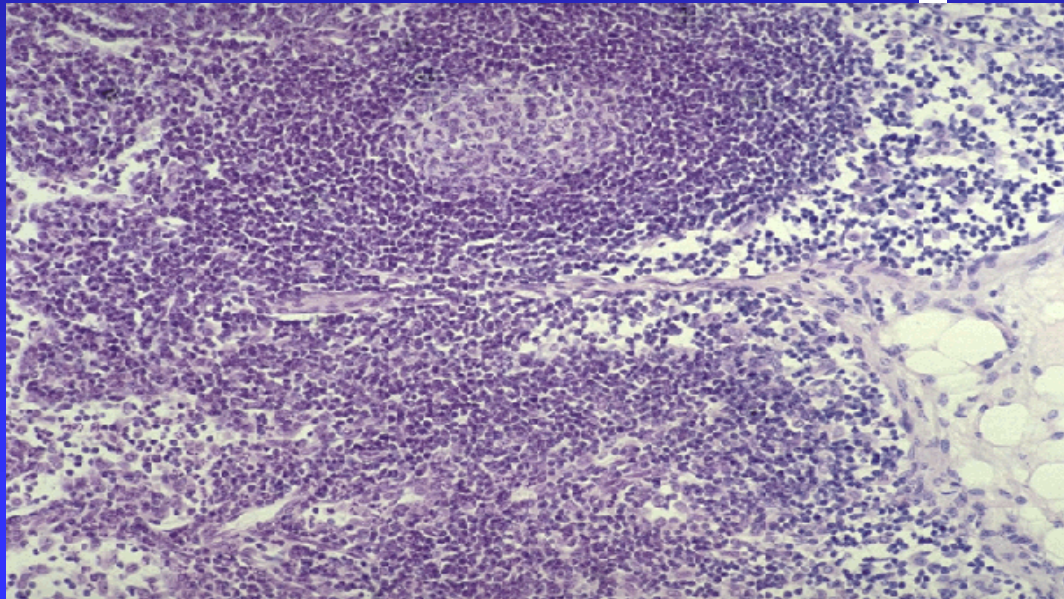

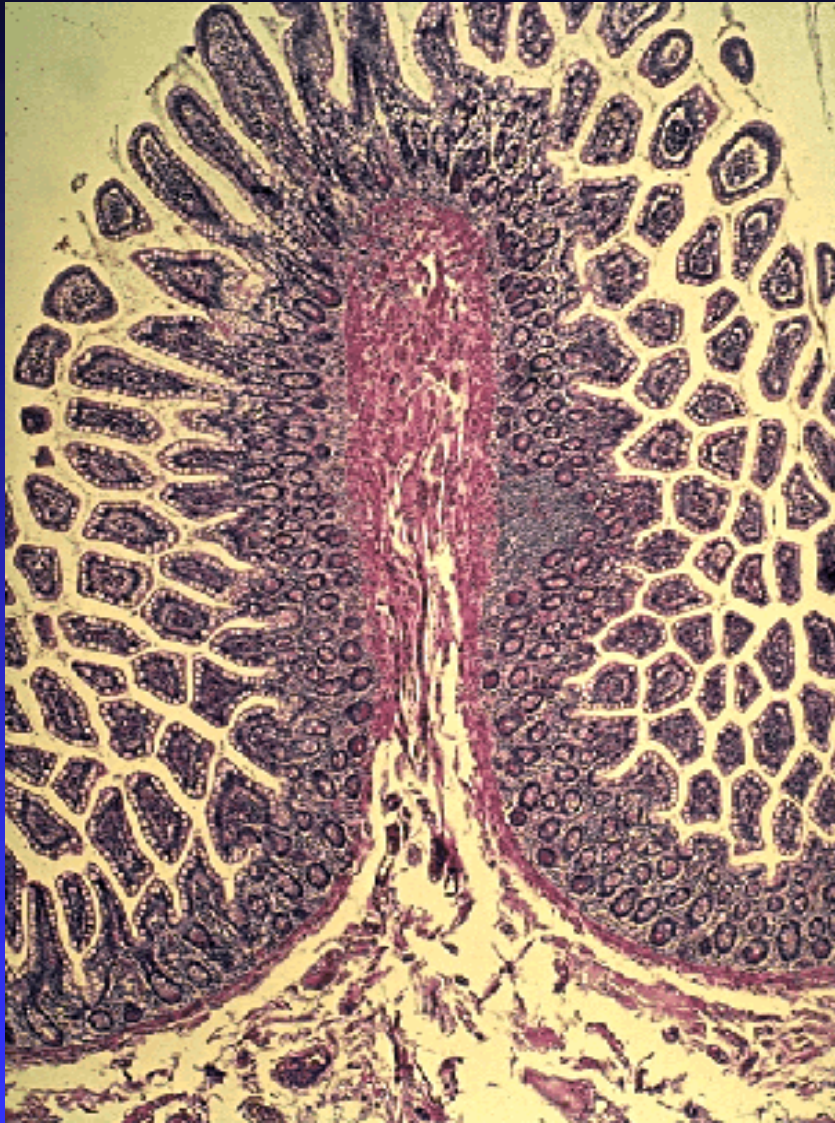

INTESTINO DELGADO 4x



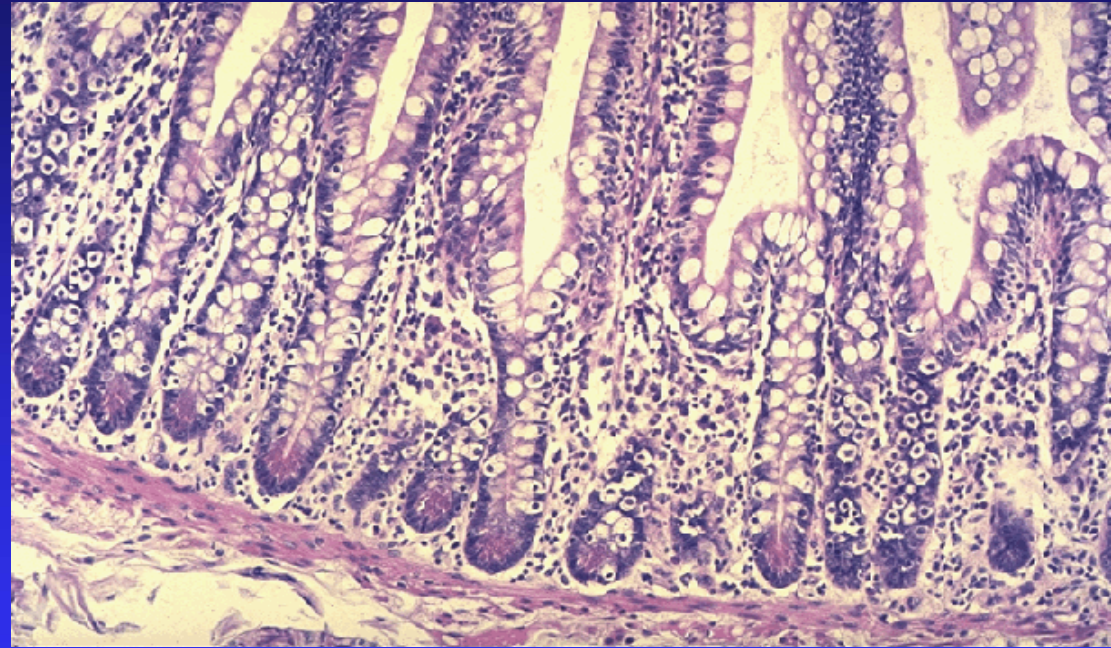

INTESTINO DELGADO 40x



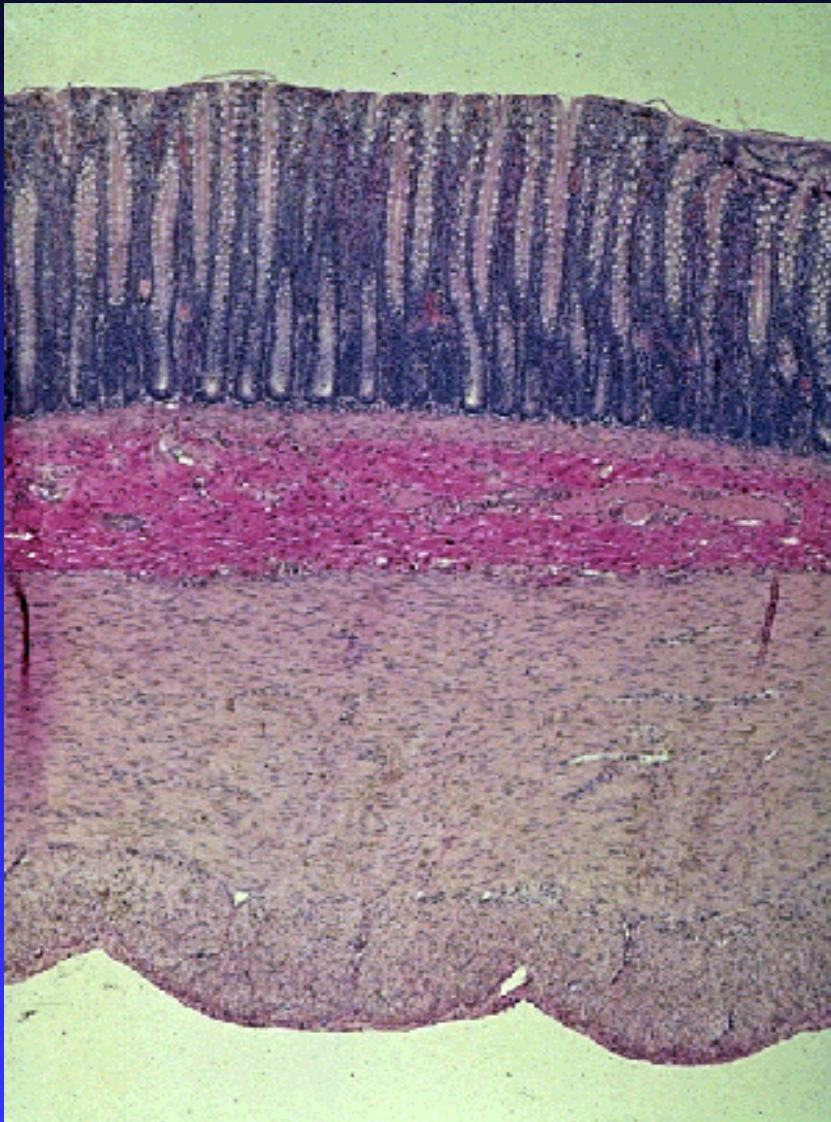

INTESTINO GRUESO 4x



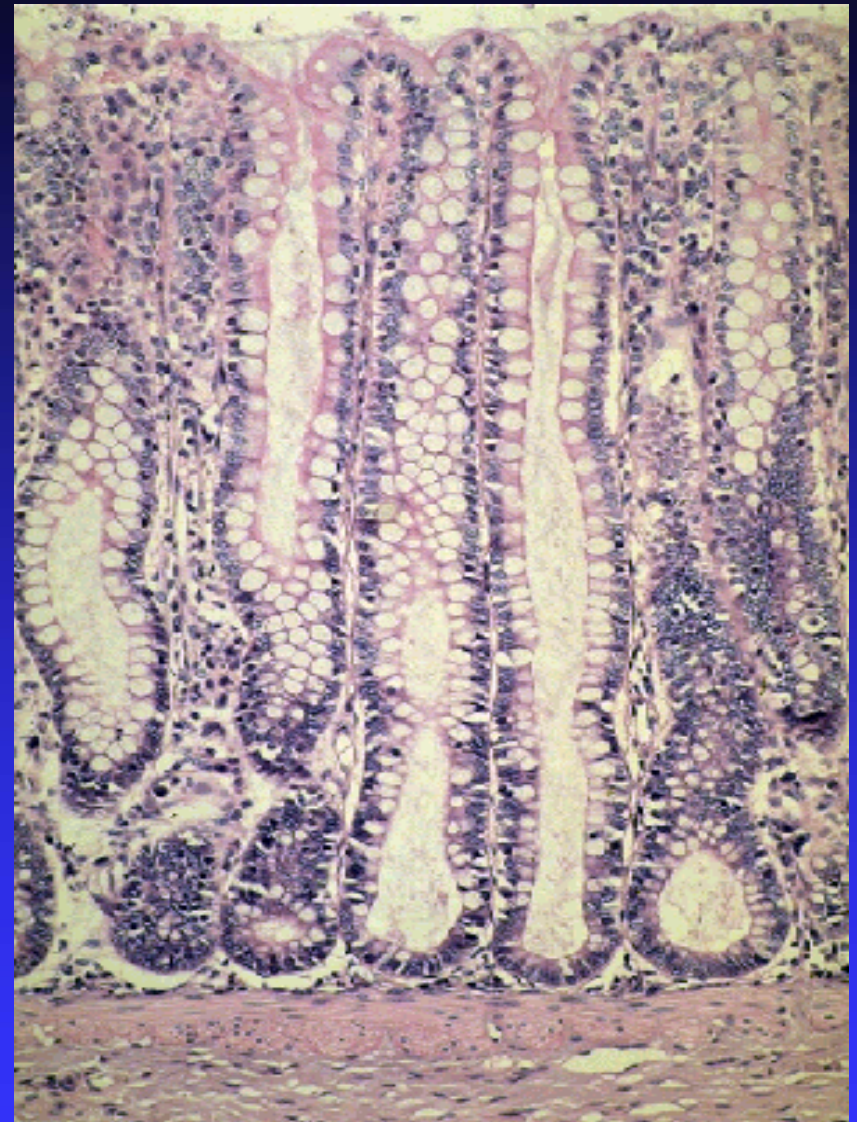

INTESTINO GRUESO 40x



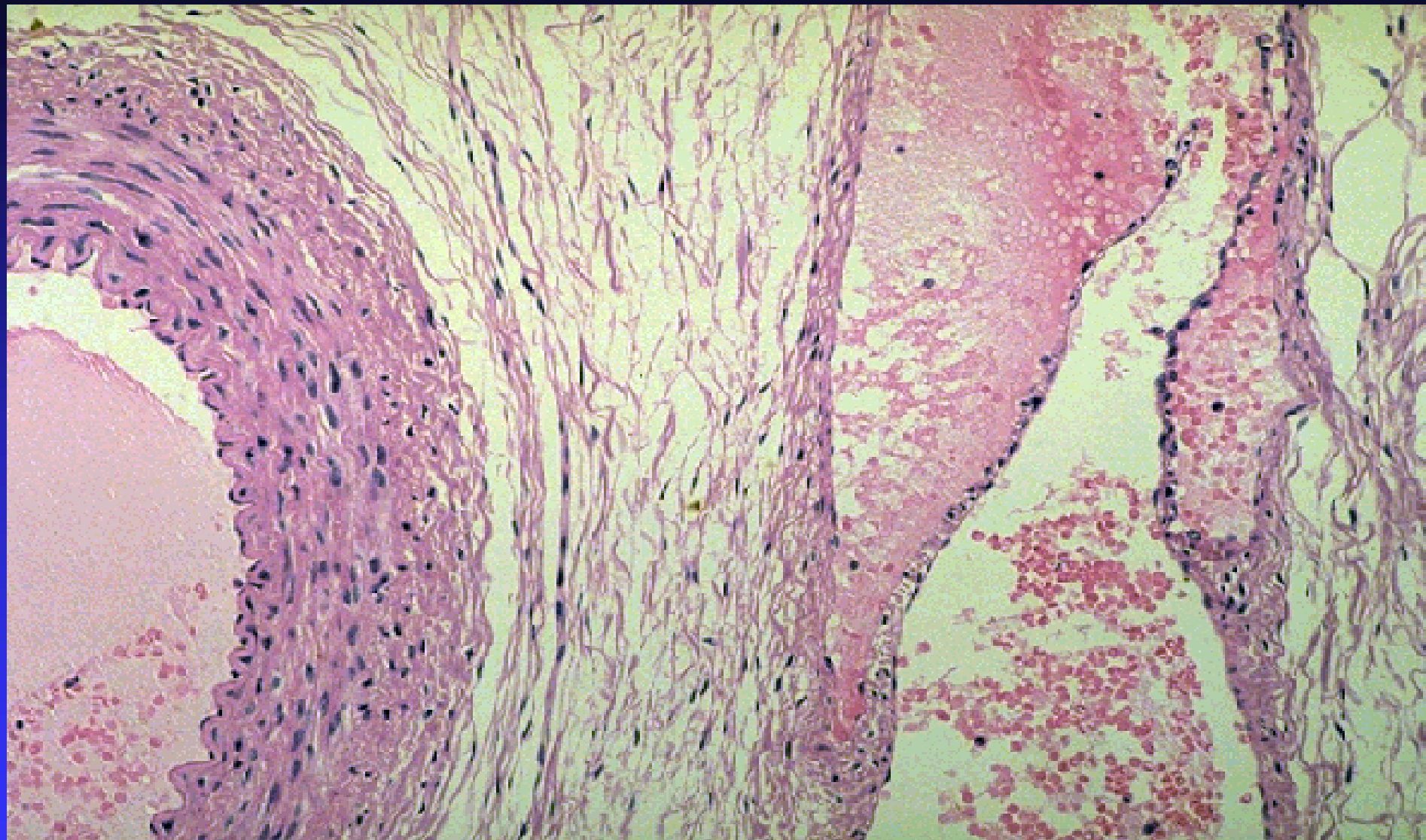

ARTERIA Y VENA 40x



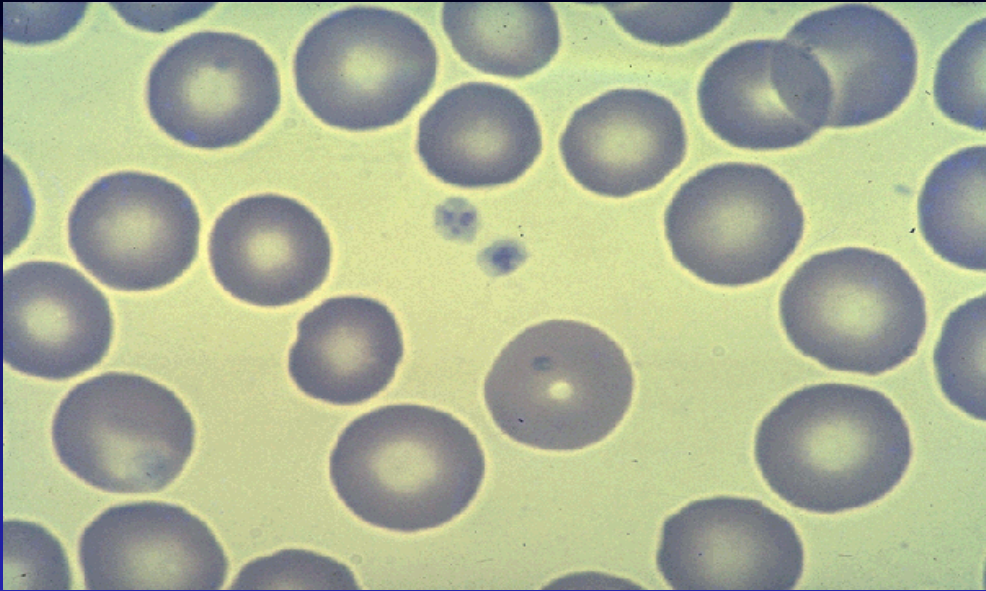

**FROTIS ERITOCITOS Y
PLAQUETAS**



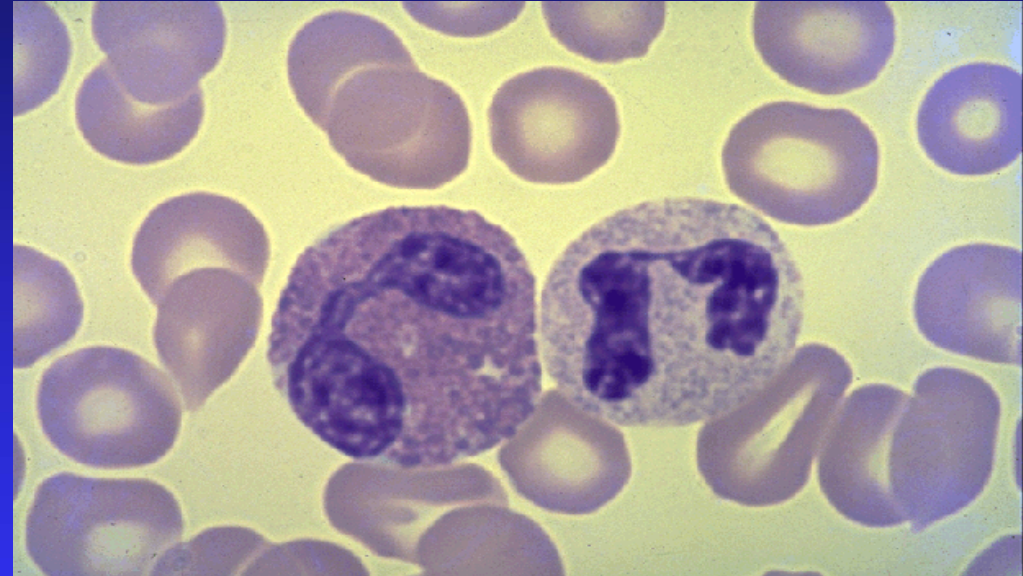

**FROTIS BASOFILO Y
NEUTROFILO**



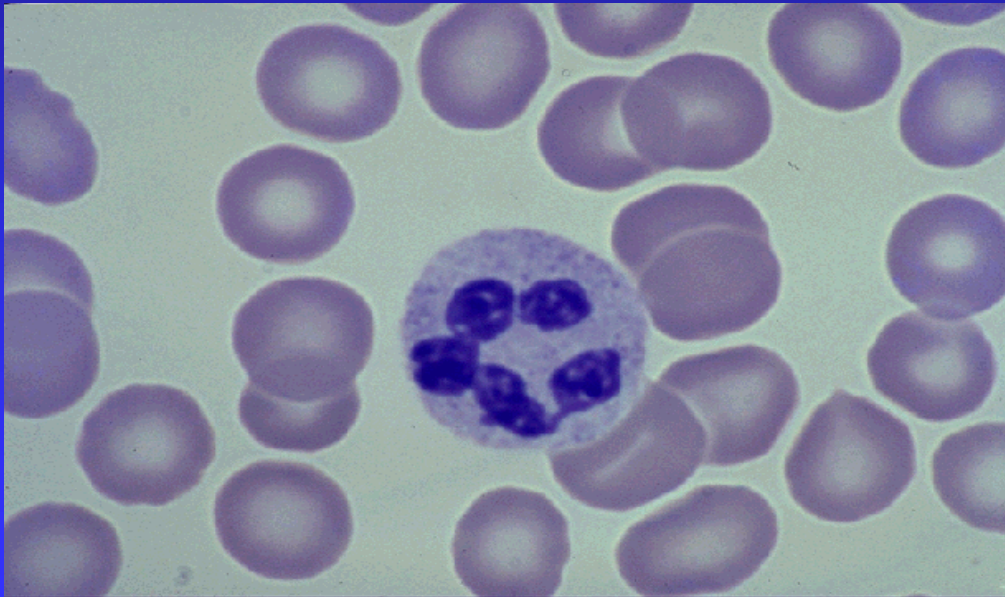

FROTIS NEUTROFILO



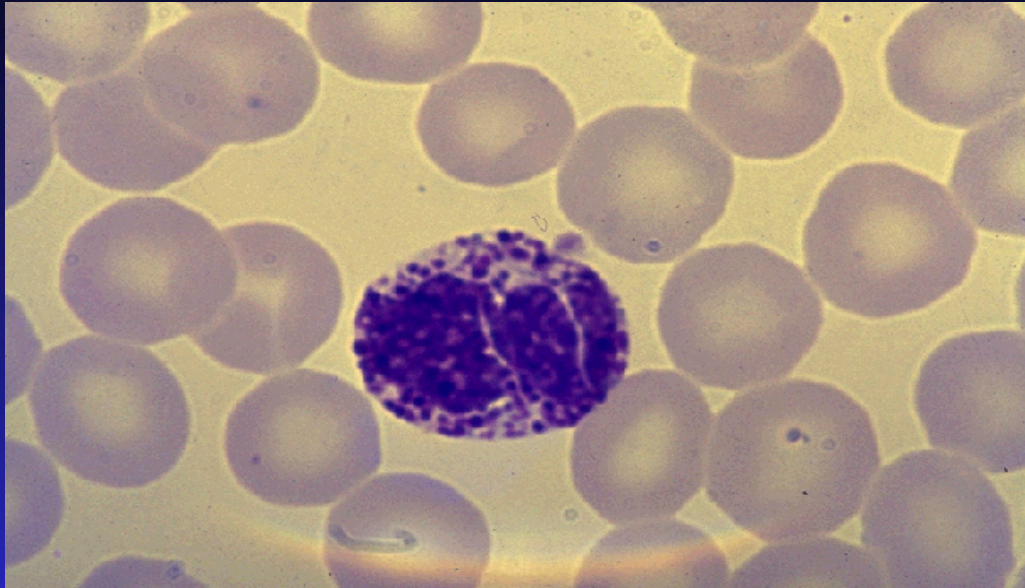

FROTIS BASOFILO



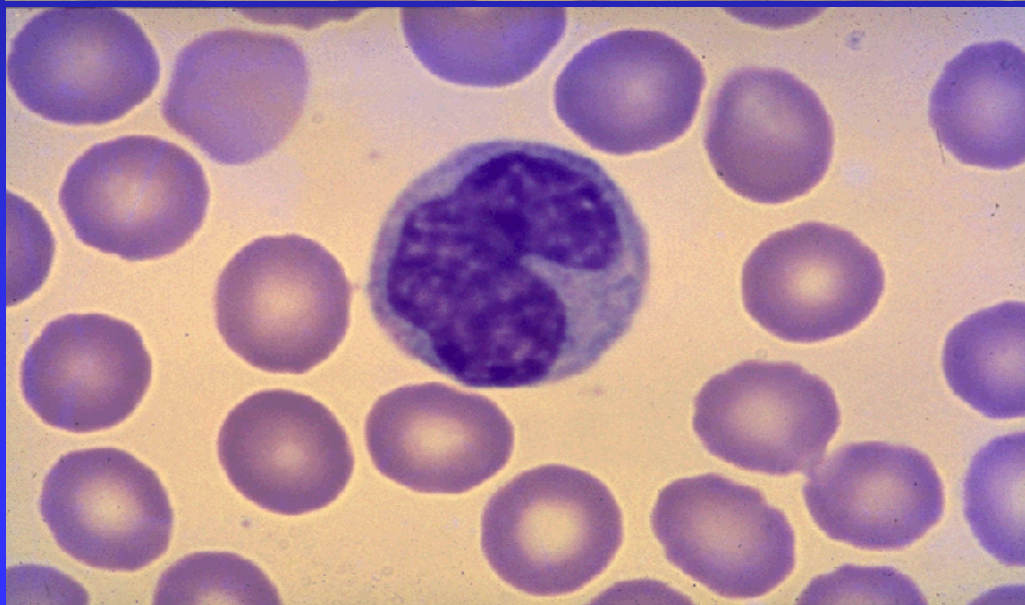

FROTIS MONOCITO



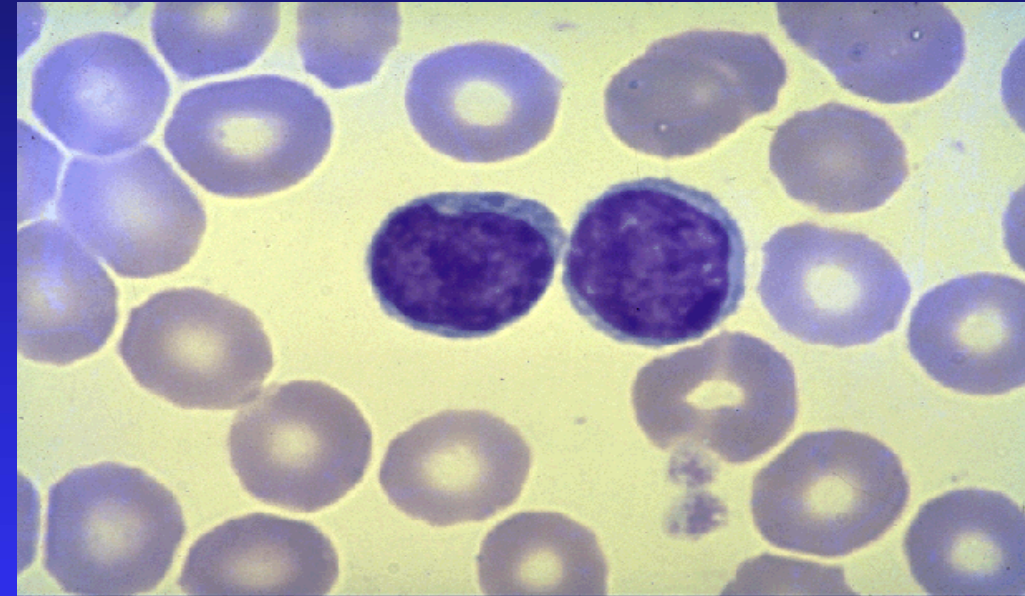

FROTIS LINFOCITO



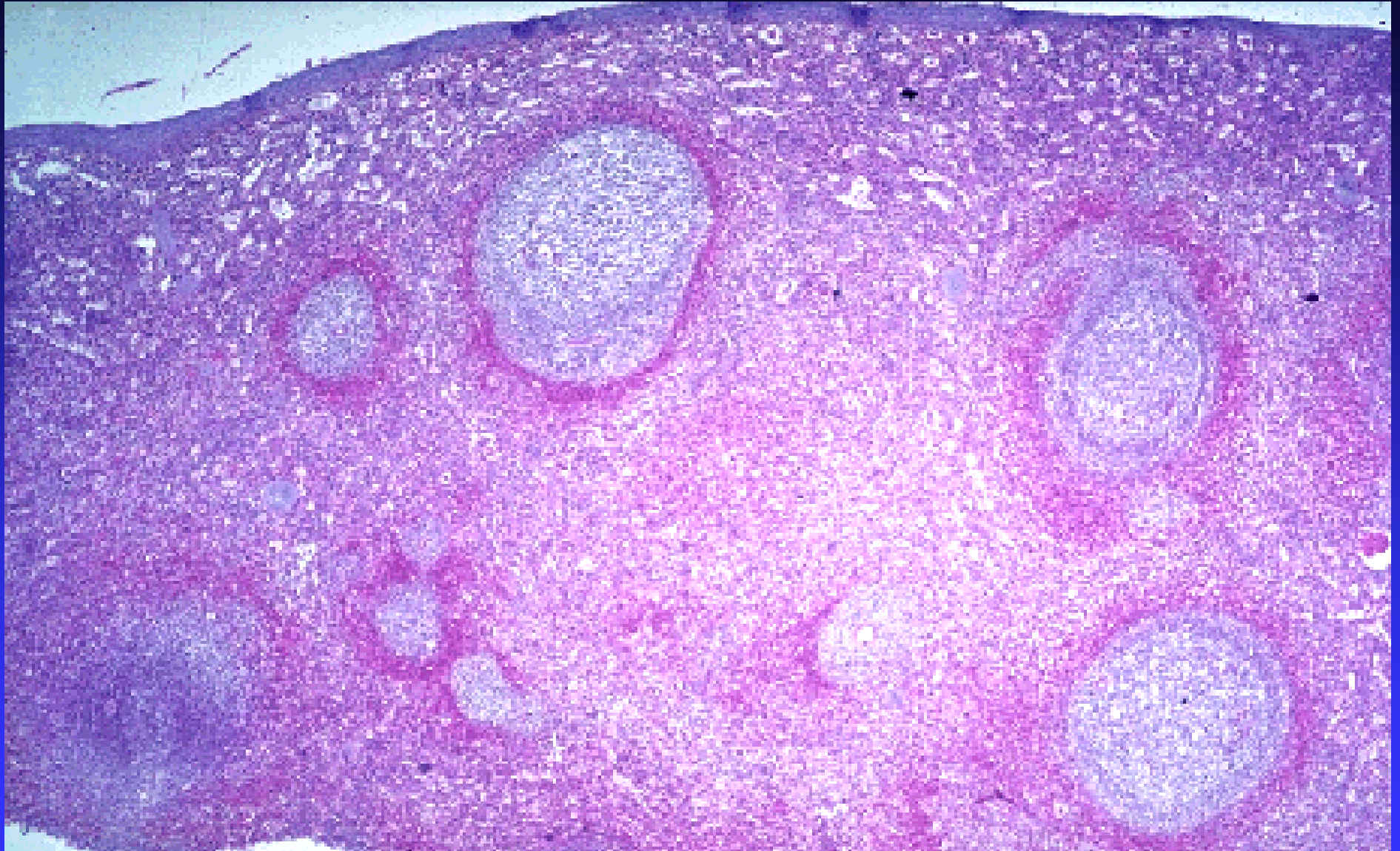

BAZO 4X



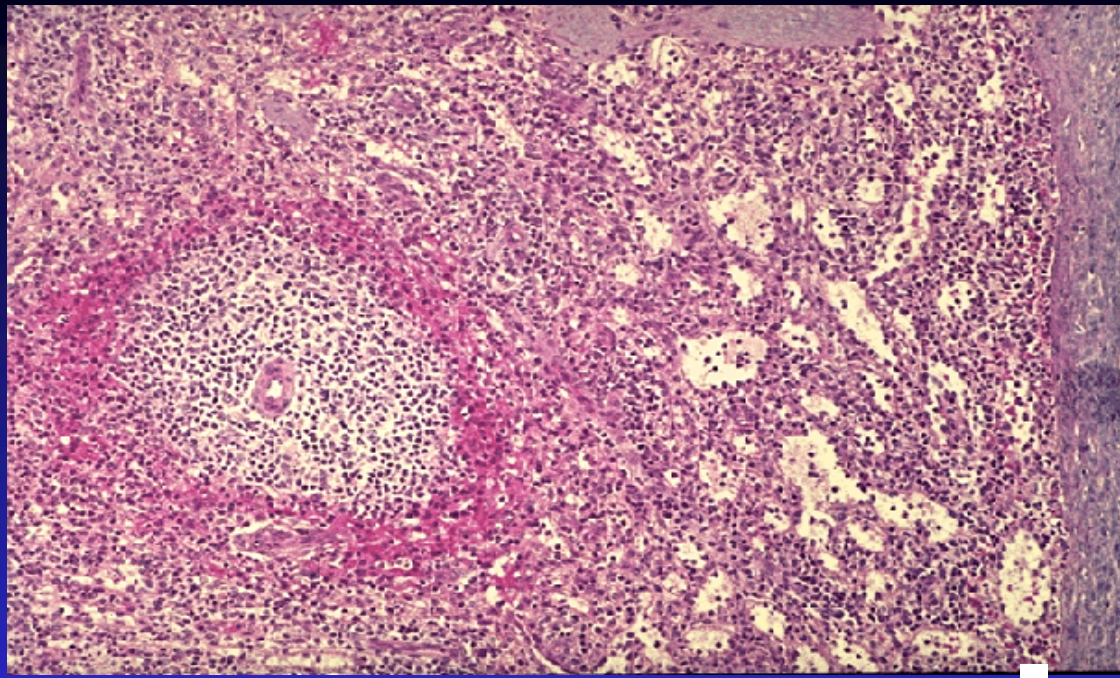

BAZO 10X



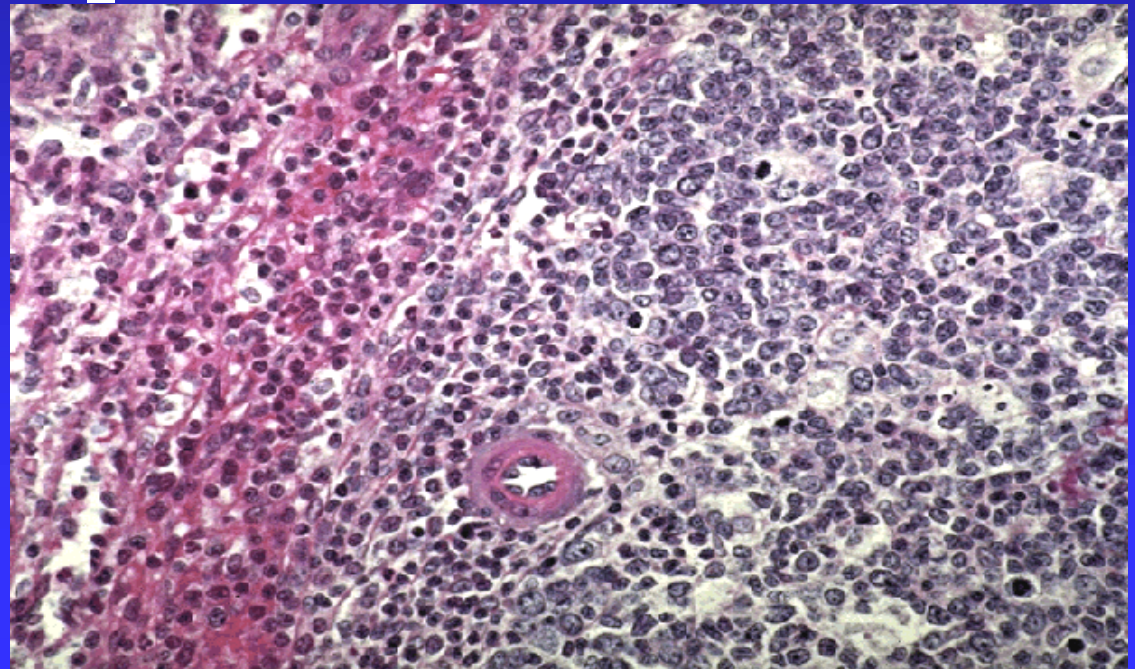

BAZO 40X



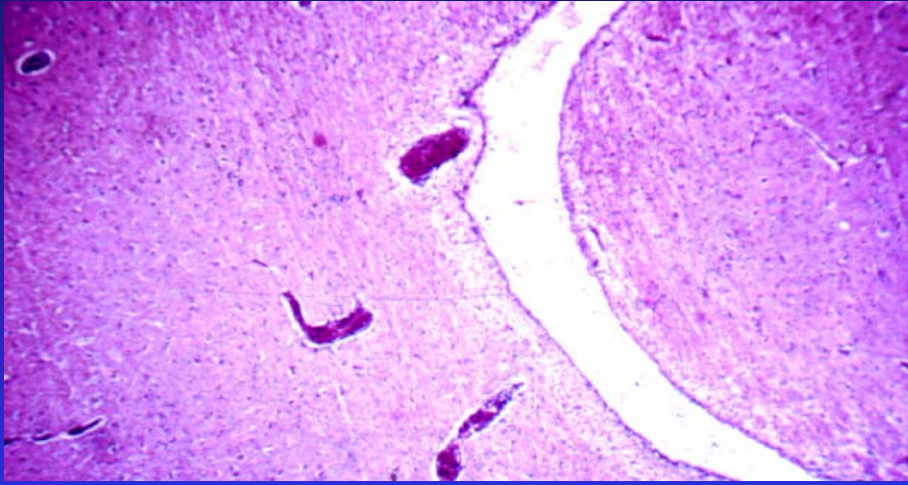

CEREBRO 4X



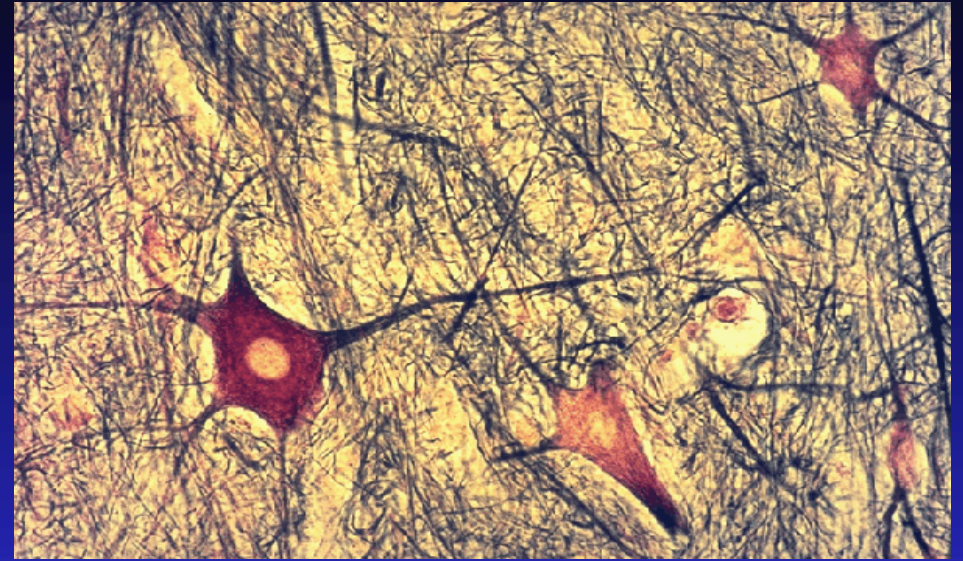

CEREBRO NEURONA 100X



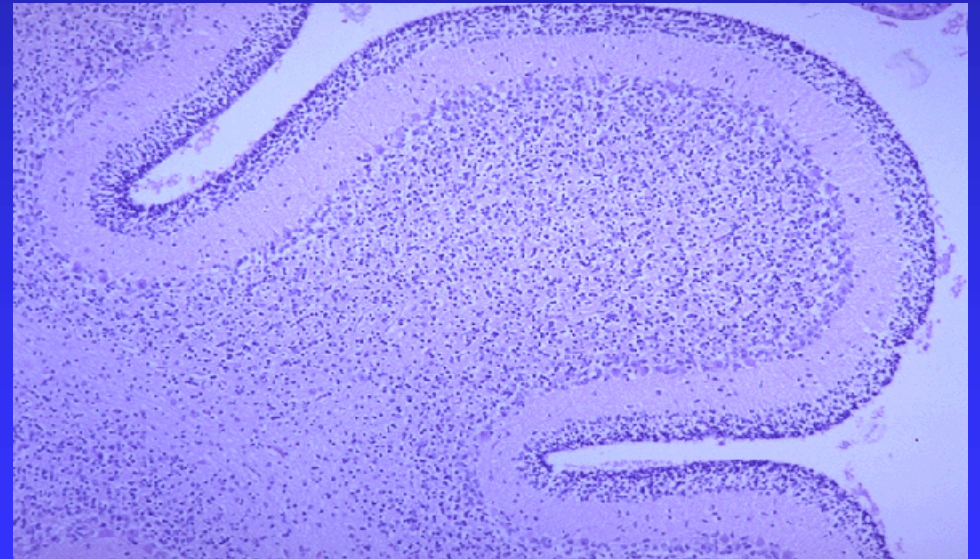

CEREBELO 4X



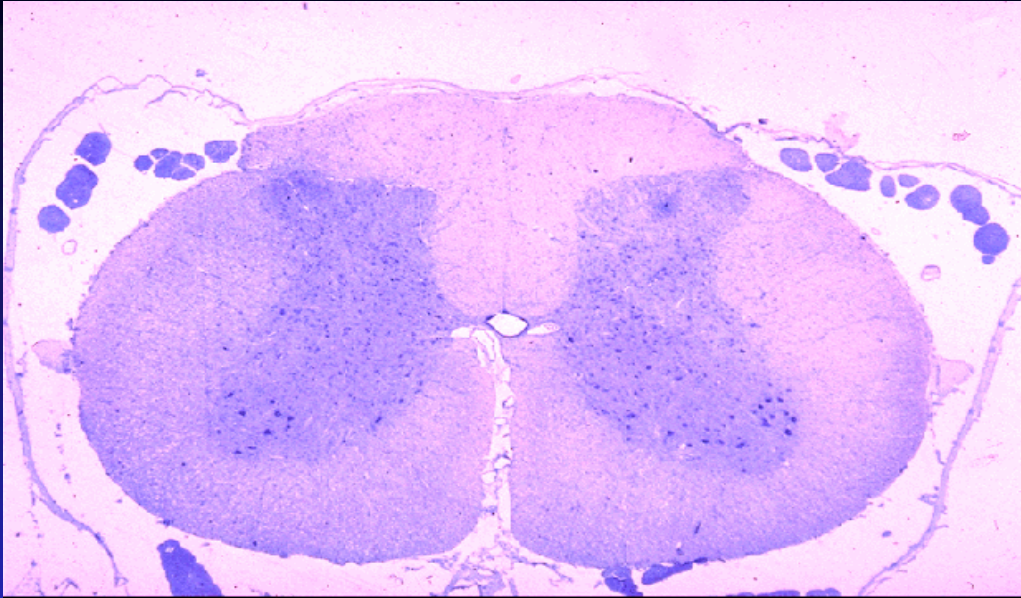

MEDULA 4X



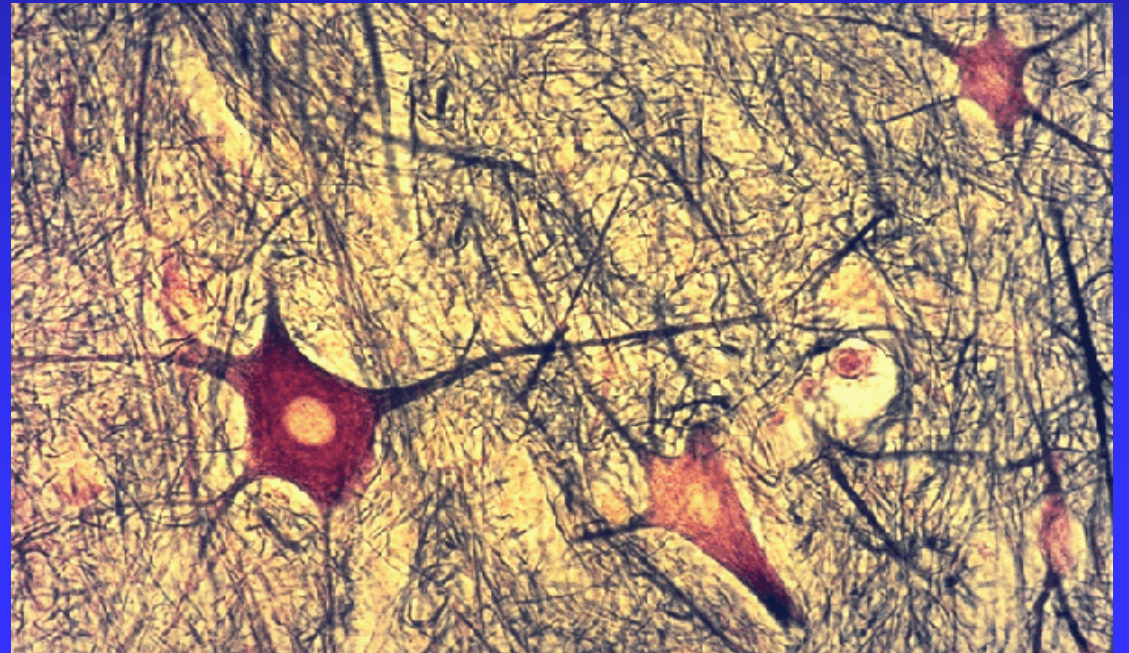

CEREBRO NEURONA 100X



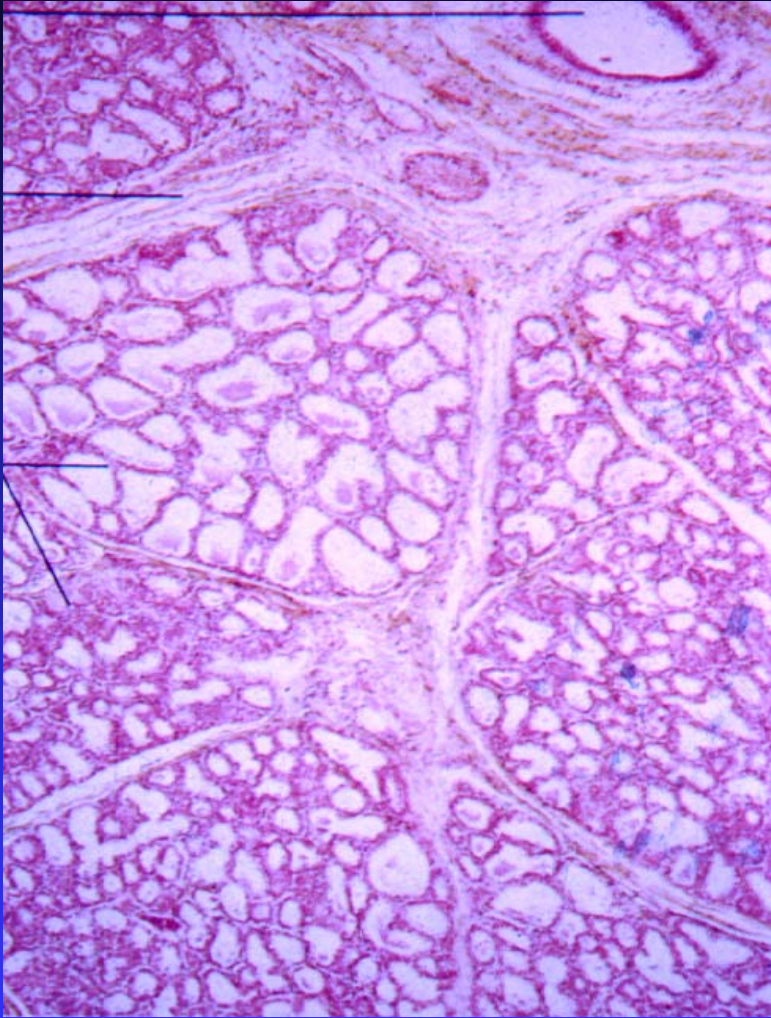

GLANDULA MAMARIA 4X



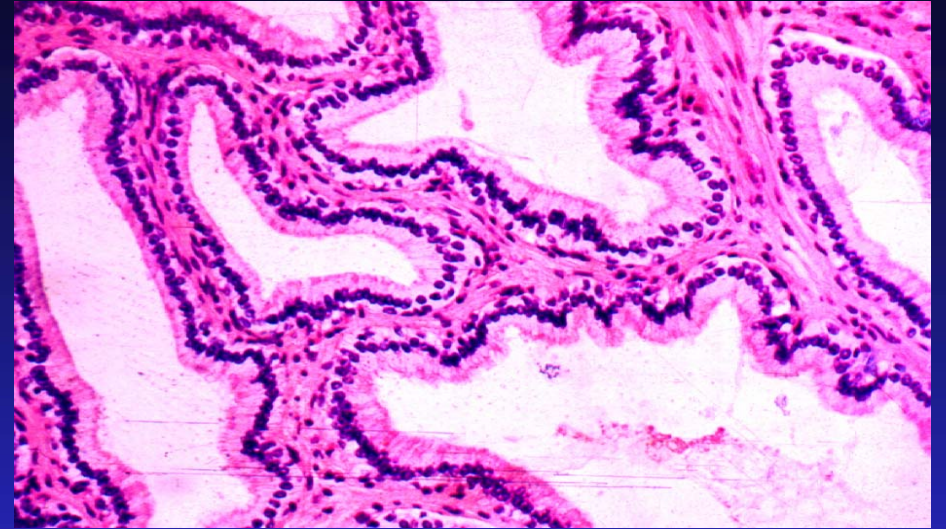

GLANDULA MAMARIA 40X



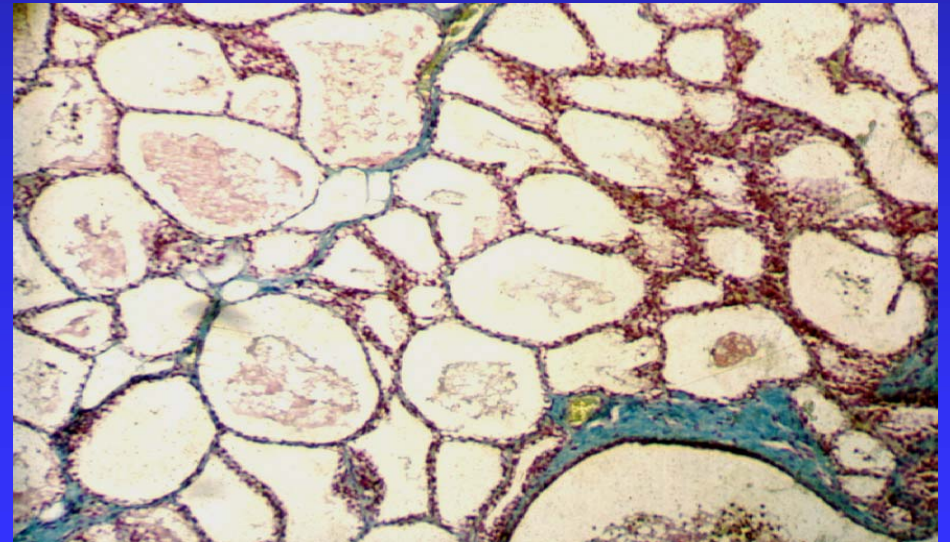

GLANDULA MAMARIA 10X



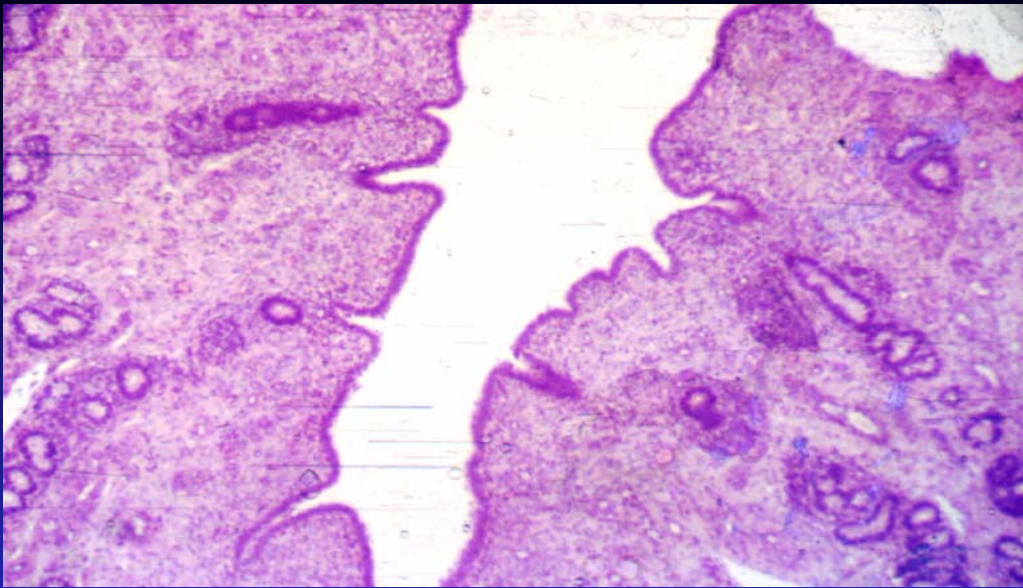

UTERO 4X



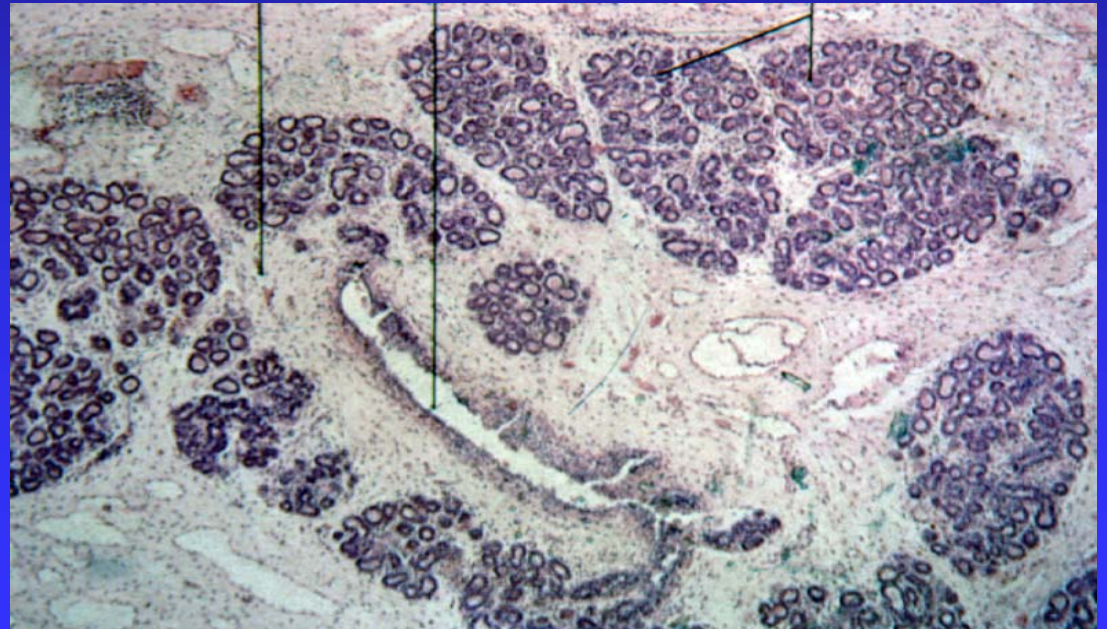

UTERO SUBMUCOSA 10X



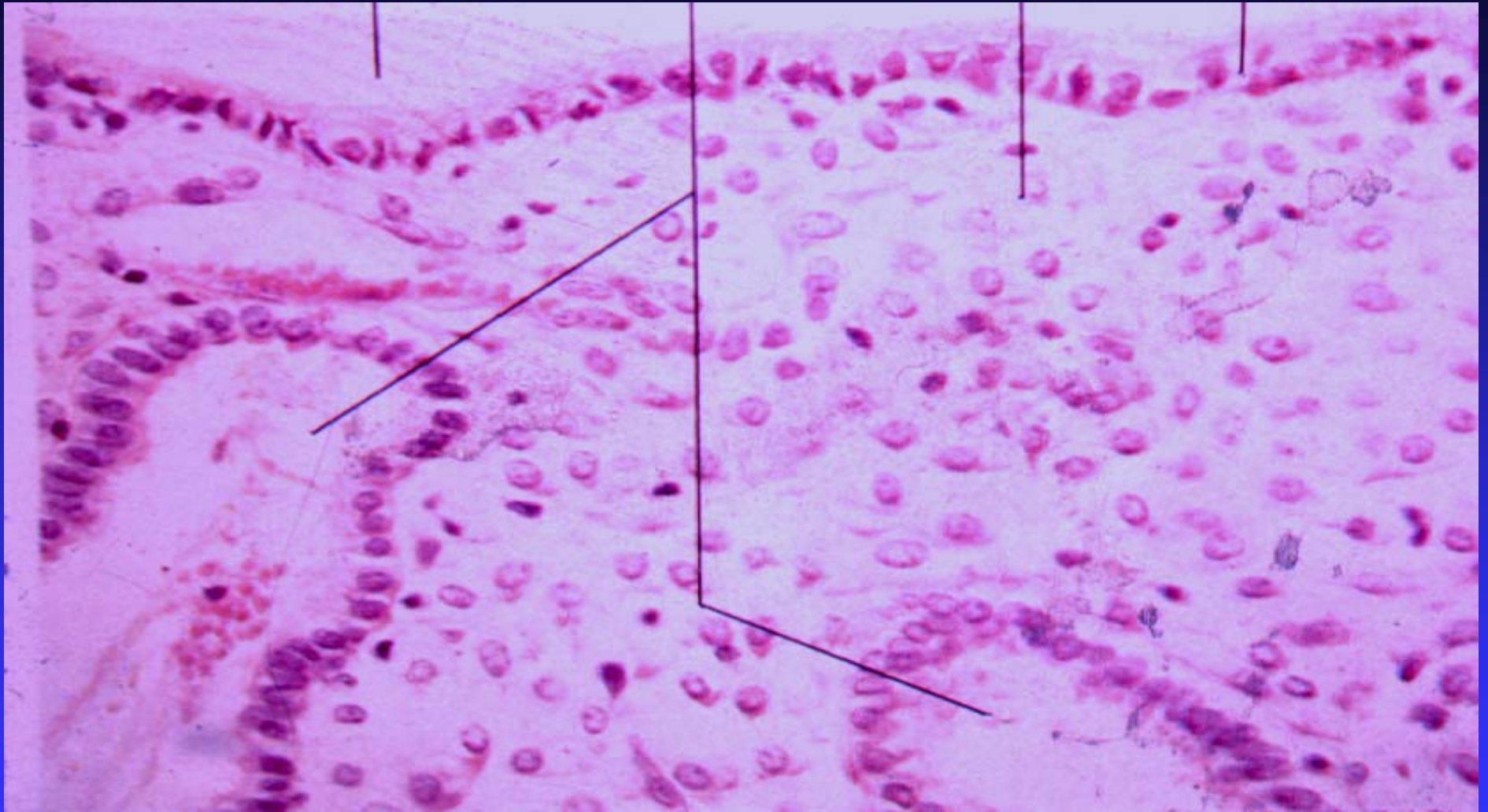

UTERO MUCOSA 100X